Case Report

Enteropathy-Type Intestinal T-Cell Lymphoma Showing Jejunoileal Fistula: Report of a Case

Fuminao T_{AKESHIMA}, ¹ Keita I_{NOUE}, ¹ Yoichi T_{ATSUTA}, ¹ Koichiro K_{ADOTA}, ¹ Terumitsu S_{AWAI}, ² Takeshi T_{SUCHIYA}, ³ Kunihiro Tsukasaki, ³ Kuniko Abe, ⁴ Sumako Yoshioka, ¹ Seiko Nakayama, ¹ Koh Abe, ¹ Yohei Mizuta, ⁵ Shigeru Kohno, ⁵ Yoshiyuki Ozono ¹

Jejunoileal fistula is an extremely rare complication in patients with intestinal lymphoma. Here, we report a Japanese male patient with enteropathy-type intestinal T-cell lymphoma presenting abdominal pain and weight loss. A jejunoileal fistula was discovered during colonoscopy and pathological diagnosis was performed preoperatively by forceps biopsy. After elective surgery for partial resections of jejunum, ileum, and sigmoid colon, eight cycles of cyclophosphamide, doxorubicin, vincristine and prednisolone chemotherapy led complete remission of the disease.

ACTA MEDICA NAGASAKIENSIA 54: 25 - 27, 2009

Keywords: Jejunoileal fistula; T-cell lymphoma; Enteropathy; Intestine

Introduction

Primary gastrointestinal lymphoma is a relatively rare disease constituting 5-10% of all gastrointestinal tumors. Most cases are derived from B cells, whereas T-cell lymphomas are rare and are often related to celiac disease. One characteristic of intestinal T-cell lymphoma is intestinal perforation, which occurs in 30-50% of patients. Jejunoileal fistula is an extremely rare complication in patients with intestinal lymphomas, and is most often caused by Crohn's disease and less frequently by diverticular disease. It is often seen in association with malnutrition and diarrhea in patients with abdominal pain. Here, we present a case of enteropathy-type intestinal T-cell lymphoma showing jejunoileal fistula.

Case report

In May 2004, a 62-year-old Japanese male presented with lower

abdominal pain, which had been developing for three years. His body weight had decreased by 10 kg in a single year. In 1999, he experienced polyradiculoneuropathy, but he had no history of celiac disease. Upper gastroendoscopy and colonoscopy at a local hospital one year earlier failed to locate the source of pain. Physical examination showed no hepatosplenomegaly or lymphadenopathy. Peripheral blood leukocyte count was 5600 (3500-9100) /mm³ without atypical lymphocytes. Total serum protein was 6.7 (6.7-8.3) g/dl with 3.6 (4.0-5.0) g/dl albumin. Serum levels of alkaline phosphatase were 183 (115-359) IU/L, aspartate aminotransferase were 11 (13-33) IU/L, alanine aminotransferase were 7 (8-42) IU/L and lactate dehydrogenase were 114 (119-229) IU/L. Human T cell leukemia virus type I antibody was negative. Serum C-reactive protein was 3.10 (<0.17) mg/dl and soluble interleukin-2 receptor was 768 (145-518) U/ml. Colonoscopy on admission (Figure 1) revealed that a large cavitary lesion had formed an intestinal fistula at a site 10 cm orally from the terminal ileum. Multiple round, elevated lesions were seen on the cavity wall. Forceps biopsy was

Address correspondence: Fuminao Takeshima, M.D., Ph.D., Department of General Medicine, Nagasaki University School of Medicine, 1-7-1, Sakamoto, Nagasaki 852-8501 JAPAN

TEL: +81-(0)95-819-7591, FAX: +81-(0)95-895-819-7372, E-mail: ftake@net.nagasaki-u.ac.jp

Received March 20, 2009; Accepted May 1, 2009

¹Department of General Medicine, Nagasaki University School of Medicine, Nagasaki, Japan

² First Department of Surgery, Nagasaki University School of Medicine, Nagasaki, Japan

³ Department of Hematology and Molecular Medicine Unit, Atomic Bomb Disease Institute, Nagasaki University School of Medicine, Nagasaki, Japan

⁴Department of Pathology, Nagasaki University School of Medicine, Nagasaki, Japan

⁵ Second Department of Internal Medicine, Nagasaki University School of Medicine, Nagasaki, Japan

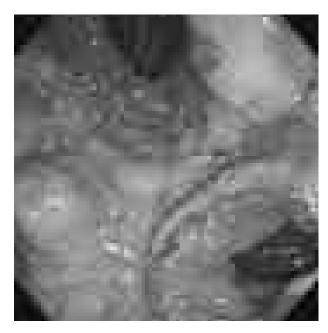

Figure 1. Colonoscopy revealed a large ulcerated mass connecting the ileum and jejunum.

performed. The specimen exhibited diffuse proliferation of atypical medium to large lymphoid cells that were positive for TIA-1, CD8 and CD3, but negative for CD20, CD4 and CD30. Enteropathy-type intestinal T-cell lymphoma was considered. Small bowel X-ray (Figure 2) showed a large cavitary lesion forming an ileojejunal fistula. Partial ileectomy, partial jejunectomy and partial sigmoidectomy were performed on June 15, 2004. The tumor measured 60×70 mm and penetrated the jejunum, adhering to the mesocolon of the Sigmoid colon. The tumor comprised diffuse

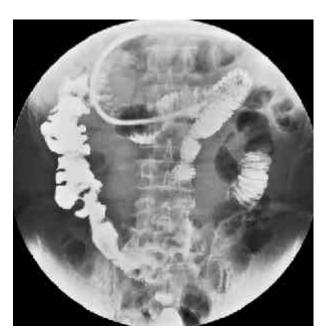

Figure 2. Small bowel X-ray confirmed a large cavitary lesion forming an ileo-jejunal fistula.

atypical large lymphoma cells (Figure 3). Immunohistochemistry of frozen sections confirmed that the lymphoma cells were positive for CD2, CD3, CD8 and TCR\$, but negative for CD4, CD16, CD56, CD57, CD103 and TCR\$. On Southern blot analysis, tumor tissue was positive for TCR C\$\$\mathbb{\eta}\$1 and TCR J\$\mathbb{\gamma}\$. Based on the histopathological, immunophenotypic and genetic findings, a diagnosis of enteropathy-type intestinal T-cell lymphoma was made.

Because remnants of the tumor were suspected to persist in this case, CHOP (cyclophosphamide, doxorubicin, vincristine and prednisolone) was initiated. The patient tolerated this therapy well and had received eight full cycles of chemotherapy in February 2005. At the last follow-up examination, four years after initial diagnosis, the patient was in good condition with no evidence of recurrence of the disease.

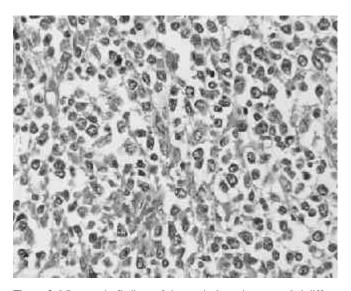

Figure 3. Microscopic findings of the surgical specimen revealed diffuse atypical large lymphoma cell infiltration. H&E, ×400

Discussion

We described a case of enteropathy-type intestinal T-cell lymphoma showing jejunoileal fistula diagnosed preoperatively by clinical and histological examination. The present patient showed severe abdominal pain and was not previously diagnosed with either celiac disease or enteropathy. Because intestinal T-cell lymphoma often arises prior to celiac disease-like symptoms, the term "enteropathy-type intestinal T-cell lymphoma", as specified by the World Health Organization Classification, is now widely accepted. Gale et al. demonstrated that only 12 of 31 patients with a diagnosis of enteropathy-type intestinal T-cell lymphoma have a documented clinical history of celiac disease and important clinical features are weight loss, abdominal pain and diarrhea. Katoh et al. demonstrated that only 7 of 18 patients with intestinal T-cell lymphoma present with enteropathy. Enteropathy-type intestinal T-cell lymphoma does not always occur with enteropathy.

Malignant lymphoma is apparently inclined to form fistulas, and since Nadal et al. first reported gastorcolonic fistula caused by ma lignant lymphoma, numerous cases describing tracheoesophageal, gastropleural, gastrosplenic, je junocolic, ie ileocolic, aortojejunal and choledodhoduodenal fistulas have been reported. Most of the organs invaded and involved in fistula formation are fixed and located in the retroperitoneum. A search of the 1966-2008 MEDLINE databases failed to find reports describing je junoileal fistula caused by malignant lymphoma. Je junoileal fistula is an extremely rare complication in patients with intestinal lymphomas.

The prognosis for enteropathy-type intestinal T-cell lymphoma is extremely poor. A multicenter prospective clinical study of 65 patients with primary intestinal lymphoma demonstrated that the two-year survival rate in patients with intestinal T-cell lymphoma is 28%, which is markedly less than in patients with intestinal B cell lymphoma (94%). Two large retrospective analyses^{3,17} in Western populations indicated that the 1-year survival rate for enteropathy-type intestinal T-cell lymphoma is 31% to 39%. The poor clinical outcome, in part, reflects emergency surgery for perforation and late diagnosis. The present case has shown favorable prognosis to date because we were able to preoperatively diagnose the condition and perform elective surgery for enteral fistula. Because the small bowel is sometimes overlooked as the cause of abdominal pain and is examined only indirectly through barium radiography, diagnosis of intestinal lymphoma tends to be delayed. It is important to examine the terminal ileum when colonoscopy is performed during examination of abdominal pain and celiac disease. Capsule endoscopy was recently developed to investigate diseases of the small intestine. Joyce et al. 18 performed capsule endoscopy to assess the extent of enteropathy-type intestinal T-cell lymphoma after chemotherapy and reported that the findings of endoscopy were correlated with those of barium radiography. Capsule endoscopy may thus be a useful modality in patients with celiac disease.

Acknowledgement

The authors gratefully acknowledge Dr. Kohichi Ohshima, First Department of Pathology, School of Medicine, Fukuoka University, Japan, for suggestions and advice regarding pathology.

References

- Daum S, Ullrich R, Heise W et al. Intestinal non-Hodgkin's lymphoma: a multicenter prospective clinical study from the German Study Group on Intestinal non-Hodgkin's Lymphoma. J Clin Oncol 21: 2740-2746, 2003
- The Non-Hodgkin's Lymphoma Classification Project. A clinical evaluation of the International Lymphoma Study Group classification of non-Hodgkin's lymphoma. Blood 89: 3909-3918, 1997
- Gale J, Simmonds PD, Mead GM, Sweetenham JW, Wright DH. Enteropathy-type intestinal T-cell lymphoma: clinical features and treatment of 31 patients in a single center. J Clin Oncol 18: 795-803, 2000
- Domizio P, Owen RA, Shepherd NA, Talbot IC, Norton AJ. Primary lymphoma of the small intestine. A clinicopathological study of 119 cases. Am J Surg Pathol 17: 429-442, 1993
- Sakakibara T, Kurasawa T, Narumi K, Kamano T, Tsurumaru M. T-cell malignant lymphoma of the ileum causing ileac fistulas: report of a case. Surg Today 32: 536-540, 2002
- 6. Pileri SA, Milani M, Fraternali-Orcioni G, Sabattini E. From the R.E. A.L. Classification to the upcoming WHO scheme: a step toward universal categorization of lymphoma entities? *Ann Oncol* 9: 607-612, 1998
- 7. Harris NL, Jaffe ES, Diebold J et al. The World Health Organization classification of neoplastic diseases of the hematopoietic and lymphoid tissues. Report of the Clinical Advisory Committee meeting, Airlie House, Virginia, November, 1997. Am Oncol 10: 1419-1432, 1999
- Katoh A, Ohshima K, Kanda M et al. Gastrointestinal T cell lymphoma: predominant cytotoxic phenotypes, including alpha/beta, gamma/delta T cell and natural killer cells. Leuk Lymphoma 39: 97-111, 2000
- De Nadal J, Bonnin C. Fistula gastrocolica por reticulosarcoma. Med Clin Barcelona 6: 312-315, 1946
- Perry RR, Rosenberg RK, Pass HI. Tracheoesophageal fistula in the patient with lymphoma: case report and review of the literature. Surgery 105: 770-777, 1989
- Adachi Y, Sato Y, Yasui H et al. Gastropleural fistula derived from malignant lymphoma. J Gastroenterol 37: 1052-1056, 2002
- Blanchi A, Bour B, Alami O. Spontaneous gastrosplenic fistula revealing highgrade centroblastic lymphoma: endoscopic findings. Gastrointest Endosc 42: 587-589, 1995
- Kumar A, West JC, Still CD, Komar MJ, Babameto GP. Jejunocolic fistula: an unreported complication of acquired immunodeficiency syndrome-associated lymphoma. J Clin Gastroenterol. 34: 194-195. 2002
- Fendel EH, Fazio VW. Extramedullary plasmacytoma of the small intestine: first case report of ileocolic fistula and review of the literature. Dis Colon Rectum 24: 633-635, 1981
- Ho YY. Aortojejunal fistula in non-Hodgkin's lymphoma. Clin Nucl Med 27: 358-359, 2002
- Scott J, Spencer JA, MacLennan KA. Choledochoduodenal fistula complicating non-hodgkin's lymphoma of the duodenum during chemotherapy. Clin Radiol 56: 508-510, 2001
- 17. Egan LJ, Walsh SV, Stevens FM, Connolly CE, Egan EL, McCarthy CF. Celiac-associated lymphoma. A single institution experience of 30 cases in the combination chemotherapy era. J Clin Gastroenterol 21: 123-129, 1995
- Joyce AM, Burns DL, Marcello PW, Tronic B, Scholz FJ. Capsule endoscopy findings in celiac disease associated enteropathy-type intestinal T-cell lymphoma. *Endoscopy* 37: 594-596, 2005