

# Nonsense mutation in *CFAP43* causes normal-pressure hydrocephalus with ciliary abnormalities

Yoshiro Morimoto, MD, PhD, Shintaro Yoshida, MD, Akira Kinoshita, PhD, Chisei Satoh, MD, PhD, Hiroyuki Mishima, DDS, PhD, Naohiro Yamaguchi, MD, PhD, Katsuya Matsuda, PhD, Miako Sakaguchi, PhD, Takeshi Tanaka, MD, PhD, Yoshihiro Komohara, MD, PhD, Akira Imamura, MD, PhD, Hiroki Ozawa, MD, PhD, Masahiro Nakashima, MD, PhD, Naohiro Kurotaki, MD, PhD, Tatsuya Kishino, MD, PhD, Koh-ichiro Yoshiura, MD, PhD, and Shinji Ono, MD, PhD

*Neurology*® 2019;92:e2364-e2374. doi:10.1212/WNL.00000000000007505

## Correspondence

Dr. Ono  
jj20170124@  
ms.nagasaki-u.ac.jp

## Abstract

### Objective

To identify genes related to normal-pressure hydrocephalus (NPH) in one Japanese family with several members with NPH.

### Methods

We performed whole-exome sequencing (WES) on a Japanese family with multiple individuals with NPH and identified a candidate gene. Then we generated knockout mouse using CRISPR/Cas9 to confirm the effect of the candidate gene on the pathogenesis of hydrocephalus.

### Results

In WES, we identified a loss-of-function variant in *CFAP43* that segregated with the disease. *CFAP43* encoding cilia- and flagella-associated protein is preferentially expressed in the testis. Recent studies have revealed that mutations in this gene cause male infertility owing to morphologic abnormalities of sperm flagella. We knocked out mouse ortholog *Cfap43* using CRISPR/Cas9 technology, resulting in *Cfap43*-deficient mice that exhibited a hydrocephalus phenotype with morphologic abnormality of motile cilia.

### Conclusion

Our results strongly suggest that *CFAP43* is responsible for morphologic or movement abnormalities of cilia in the brain that result in NPH.

## RELATED ARTICLE

### Editorial

Insights into the pathogenesis of normal-pressure hydrocephalus

Page 933

From the Departments of Neuropsychiatry (Y.M., N.Y., H.O.) and Otolaryngology-Head and Neck Surgery (C.S.), Unit of Translation Medicine, and Department of Human Genetics (S.Y., A.K., H.M., K.-i.Y., S.O.), Nagasaki University Graduate School of Biomedical Sciences; Department of Tumor and Diagnostic Pathology, Atomic Bomb Disease Institute (K.M., M.N.), Central Laboratory, Institute of Tropical Medicine (NEKKEN) (M.S.), and Gene Research Center, Center for Frontier Life Sciences (T.K.), Nagasaki University; Department of Infectious Diseases (T.T.) and Child and Adolescent Psychiatry Community Partnership Unit (A.I.), Nagasaki University Hospital; Department of Cell Pathology (Y.K.), Graduate School of Medical Sciences, Kumamoto University; and Department of Clinical Psychology, Faculty of Medicine (N.K.), Kagawa University, Takamatsu, Japan.

Go to [Neurology.org/N](http://Neurology.org/N) for full disclosures. Funding information and disclosures deemed relevant by the authors, if any, are provided at the end of the article.

The Article Processing Charge was funded by Japan Society of Promotion of Science.

This is an open access article distributed under the terms of the Creative Commons Attribution-NonCommercial-NoDerivatives License 4.0 (CC BY-NC-ND), which permits downloading and sharing the work provided it is properly cited. The work cannot be changed in any way or used commercially without permission from the journal.

## Glossary

**FAB** = Frontal Assessment Battery; **GATK** = Genome Analysis Toolkit; **H&E** = hematoxylin & eosin; **IF** = immunofluorescent staining; **IgG** = immunoglobulin G; **MMSE** = Mini-Mental State Examination; **NPH** = normal-pressure hydrocephalus; **PCD** = primary cilia dyskinesia; **SNV** = single-nucleotide variant; **TEM** = transmission electron microscopy; **TUG** = Timed Up and Go test; **WES** = whole-exome sequencing; **WT** = wild-type.

Normal-pressure hydrocephalus (NPH) usually occurs sporadically, but several studies have shown its familial aggregation.<sup>1,2</sup> In 2011, a large family featuring individuals with NPH through 3 generations was reported.<sup>3</sup> Although family studies have suggested that genetic factors underlie the development of NPH, the genetic risk factors of NPH have remained unclear.

Whole-exome sequencing (WES) is a powerful tool to detect genes causative of single-gene neurodegenerative diseases.<sup>4,5</sup> However, to our knowledge, no studies have explored genes causative of NPH using WES. To identify genes related to NPH, we performed WES on one Japanese family with several members with NPH and identified a loss-of-function variant in the *CFAP43* gene linked to this disease in this family. Next, we generated *Cfap43* knockout mice, and the model showed clear dilation of the lateral and third ventricles of the brain similar to human NPH. We show that mutation in *CFAP43* elicits abnormalities in cilia and leads to NPH.

## Methods

### Clinical presentation of a Japanese family with multiple patients with NPH

The proband was a 55-year-old woman (II-1, figure 1A). She was hospitalized owing to major symptoms including gait impairment (decreased step height, length, and cadence; Timed Up and Go test [TUG]: 33 seconds), cognitive impairment (Mini-Mental State Examination [MMSE]: 24/30, Frontal Assessment Battery [FAB] at bedside: 3/18), and urinary incontinence. Her CSF opening pressure was 150 mm H<sub>2</sub>O, CSF total protein 38 mg/dL, CSF glucose 64 mg/dL, and CSF chlorine 128 mEq/L. Her symptoms improved temporarily after a tap test (72 hours after tap test: TUG 25 seconds, MMSE 25/30, FAB 9/18). MRI of her brain showed significant dilation of the third, lateral ventricle and Sylvian fissure and high-convexity tightness (figure 1, C–E). She was diagnosed with NPH, in accordance with the reported criteria.<sup>6</sup> She also had recurrent respiratory tract infection and chronic sinusitis but did not show bronchiectasis or visceral inversions. She died of pneumonia at 60 years of age. In addition, 2 of her brothers (II-4 and II-7) also showed 3 major symptoms of NPH. II-7 began to show gait impairment, urinary incontinence, and cognitive impairment (MMSE 24/30) at age 44. His brain MRI showed significant dilation of the third, lateral ventricle and Sylvian fissure and high-convexity tightness (figure 1E), and he also had recurrent respiratory tract infection and chronic sinusitis. He was also diagnosed with NPH. Their mother developed hydrocephalus at age 50 and died at 62 years of age (I-7,

figure 1A). None of the patients in this family had a history of diseases causing secondary NPH, including head trauma, intracerebral haemorrhage, or meningitis. The patients in this family (II-1, II-4, and II-7) were unmarried, and there was no information about infertility. Other siblings (II-2, II-3, II-5, II-6, and II-8) did not show any symptoms of NPH or chronic infection.

### Samples and DNA extraction

We recruited 5 members of the family for WES and Sanger sequencing, which comprised 2 affected and 3 unaffected individuals (II-1, II-2, II-6, II-7, and II-8). A total of 10 mL of peripheral blood was collected from each individual after obtaining written informed consent, and genomic DNA was extracted from blood lymphocytes using QIAamp DNA Midi Kit (Qiagen, Hilden, Germany). Experimental procedures were approved by the Committee for Ethical Issues on Human Genome and Gene Analysis at Nagasaki University.

### Whole-exome sequencing

We performed WES on 3 individuals in this family (II-1, II-6, and II-8), including 1 individual with NPH and 2 unaffected individuals, using the SureSelect Human All Exon V4+UTRs kit (Agilent Technologies, Santa Clara, CA). We also performed massively parallel sequencing using the 5500 SOLiD system (Thermo Fisher Scientific, Waltham, MA).

### Sequencing data analysis

NovoAlignCS software (Novocraft, Selangor, Malaysia) version 1.02.03 was used to align SOLiD reads on the hg19/GRCh37 reference genome sequence. Aligned reads were sorted using Novosort software (Novocraft) version 1.00.01. PCR and optical duplications were removed using MarkDuplicates in the Picard tools package (broadinstitute.github.io/picard/) version 1.84. Genome Analysis Toolkit (GATK)<sup>7</sup> version 3.4–46 was used to perform local realignment (Indel-Realigner), variant call (HaplotypeCaller), multiple sample joint call (GenotypeGVCFs), and depth measurement (DepthOfCoverage). Raw single-nucleotide variants (SNVs) and small insertions/deletions (indels) were hard-filtered in accordance with GATK best practice.<sup>8</sup> Passed variants were annotated using the ANNOVAR software.<sup>9</sup> This procedure was executed using an in-house workflow management tool.<sup>10</sup> The average mean depth of all samples was 57.07 (II-1: 59.01, II-6: 51.93, II-8: 60.28) and the average coverage rate of >×10 depth regions was 94.13% (II-1: 94.7%, II-6: 93.3%, II-8: 94.4%).

### Selection of familial pathogenic substitutions

To detect the familial pathogenic mutation from WES data, deleterious variants corresponding to the following criteria

**Figure 1** Pedigree, mutation, and MRI



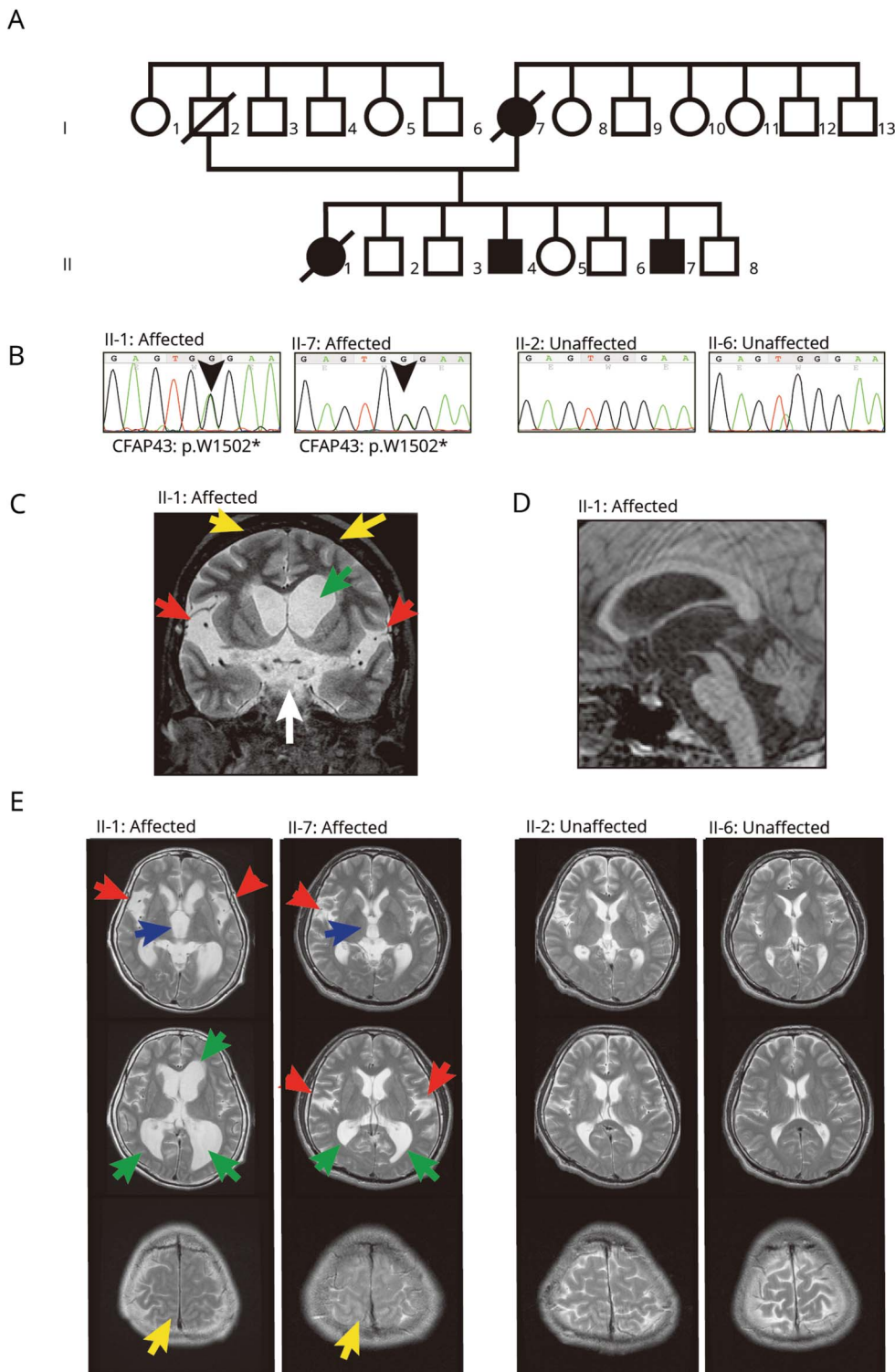

(A) Japanese family with multiple individuals with normal-pressure hydrocephalus (NPH). Black symbol represents individuals (I-7, II-1, II-4, and II-7) diagnosed with NPH with recurrent respiratory and sinus infection. (B) The nonsense mutation (chr10:105893468C>T on hg19, p.W1502X in ENST00000357060.3) in *CFAP43* segregated with the hydrocephalus phenotype. (C–E) MRI demonstrated remarkable dilation of the lateral ventricle and Sylvian fissure in affected individuals (II-1, II-7). (C) Coronal MRI of II-1. Dilation of lateral ventricle (green arrow), Sylvian fissure (red arrows), and interpeduncular cistern (white arrow). In addition, high-convexity tightness (yellow arrows) was observed. (D) Sagittal MRI of II-1. The stenotic site in cerebral aqueduct was not observed. (E) Axial MRI of family members. MRI demonstrated dilation of the third ventricle (blue arrows), lateral ventricle (green arrows), and Sylvian fissure (red arrows) and high-convexity tightness (yellow arrows) in affected individuals (II-1, II-7), but not in unaffected individuals (II-2, II-6).

were considered as pathogenic candidates: (1) variants: lead stop gain, stop loss, nonsynonymous, or splice site mutations, in accordance with GENCODE basic version 19 downloaded from the UCSC genome browser; (2) alternative allele frequencies at variant loci  $\leq 0.5\%$  in the following databases: 1000 Genomes Project data on all populations released October

2014,<sup>11</sup> NIH National Heart, Lung, and Blood Institute<sup>6515</sup> exome data (evs.gs.washington.edu/EVS/), Exome Aggregation Consortium (ExAC) exome data,<sup>12</sup> Human Genomic Variation Database (HGVD) exome data of 1,208 individuals collected in Japan,<sup>13</sup> and SNV allele frequency collected from whole-genome sequencing data of a population of 2,049

healthy Japanese (2KJPN) (ijgvd.megabank.tohoku.ac.jp); (3) mutations not included in the UCSC segmental duplication region; and (4) rare SNVs defined as damaging by functional annotation programs (Polyhen<sub>2</sub>,<sup>14</sup> SIFT,<sup>15</sup> PROVEN,<sup>16</sup> or MutationTaster<sup>17</sup>). After this filtration, 13 substitutions remained as potential candidates, all data with latest annotation and allele frequencies of which are available from Dryad (supplemental data, doi.org/10.5061/dryad.d82n3f8).

### Sanger sequencing

We performed Sanger sequencing of 13 substitutions exclusively found in this family that emerged from WES. Chr7:149489295;G>T in the *SSPO* gene and chr10:105727538;T>C in the *SLK* gene were not sequenced because of technical difficulties. All primers were designed using Primer3.<sup>18</sup> Genomic DNA (5 ng) was amplified using KOD FX Neo polymerase (Toyobo, Osaka, Japan) by PCR in 20- $\mu$ L reactions. Sequence reactions were performed using the BigDye Terminator Cycle Sequencing Kit v3.1 (Applied Biosystems, Foster City, CA), in accordance with the manufacturer's instructions. After purification using CleanSEQ (Agen Court, Sugar Land, TX), the products were separated on an ABI Genetic Analyzer 3130 (Applied Biosystems) and the electropherograms were visually evaluated using 4Peaks software.<sup>19</sup>

### Generation of CFAP43 knockout mouse using CRISPR-Cas9 technology

We designed guide RNA onto exon 35 of mouse ortholog *Cfap43*, corresponding to the mutation position in the family, to knock out the gene. Single-guide RNA was designed using the ATUM gRNA Design Tool (atum.bio/eCommerce/cas9/input) as follows: 5'-GATGGAGGACCTAAAC-CAGA-3'. Single-guide RNA, crRNA, and tracrRNA (FAS-MAC, Kanagawa, Japan) were injected into wild-type (WT) zygotes using a microinjector system: Olympus IX70 Fluorescence Microscope Cutaway (Olympus, Tokyo, Japan), TransferMan NK2 (Eppendorf, Hamburg, Germany), FemtoJet 4i (Eppendorf), and Cell Tram Oil (Eppendorf). After RNA injection, zygotes were cultured until the blastocyst stage in vitro and then transferred to the uteri of recipient pseudopregnant females. To verify the genotype of the mice, PCR amplification was performed using KOD FX Neo polymerase from mouse DNA and products were cloned into the T-vector (Takara-bio, Kusatsu, Japan) for sequencing. PCR primers were as follows: forward, 5'-GGGAAATAA-GAAAAGAGTCATGGA-3'; reverse, 5'-CACATGCTT-TATCCAGGAGGA-3'. Experimental procedures were approved by the Ethics Review Committee for Animal Experimentation at Nagasaki University.

### Quantitative RT-PCR

Total RNA was extracted from mouse brain and tracheal tissues using NucleoSpin RNA Plus (MACHERY-NAGEL, Düren, Germany). One microgram of total RNA was converted into cDNAs with ReverTra Ace qPCR RT Master Mix with gDNA

remover (Toyobo). Fifty nanograms of cDNA was used as a template for amplification using THUNDERBIRD SYBR qPCR MiX (Toyobo) to quantify the expression on LightCycler 480 System II (Roche, Basel, Switzerland) in 10- $\mu$ L reactions. Mouse *Gapdh* (forward, 5'-CTGCACCACCAACTGCTTAG-3'; reverse, 5'-TTCAGCTCAGGGATGACCTT-3') was used as an internal control and mouse *Cfap43* q-PCR primers were as follows (forward, 5'-AGGACAAAAGAAAGTTGCTAGCA-3; reverse, 5'-TCCAATCTGAATGGCAATCAC-3'). The presence of a single PCR amplicon was confirmed by melting curve analysis. mRNA expression was quantified using the  $2^{-\Delta\Delta Ct}$  method and Student *t* test was applied for 2-sample significance tests.

### Histologic analysis of mouse tissues

Fresh mouse brain and tracheal tissues were fixed in 10% formalin for 72 hours, embedded in paraffin, and then sectioned at 5- $\mu$ m intervals for tissue slides. After deparaffinization, slides were stained with hematoxylin & eosin (H&E) by standard methods for the visualization of structures. We viewed and photographed sections using BZ-9000 All-in-one Fluorescence Microscope (Keyence, Osaka, Japan).

For immunohistochemical staining, tissue slides were deparaffinized, rehydrated, and rinsed in Tris-buffered saline. For antigen retrieval, tissue sections were microwaved for 20 minutes in 10 mM citrate buffer using an MI-77 microwave processor (Azumaya Corporation, Tokyo, Japan). Then, sections were blocked in DAKO Protein Block Serum-Free (Dako, Carpinteria, CA) for 1 hour at room temperature, followed by incubation for 1 hour at room temperature with primary antibodies.

Immunofluorescent staining was also performed using the following primary antibodies: monoclonal anti-acetylated tubulin antibody, polyclonal anti-SPEF2 antibody, and anti-RSPH4A antibody (all from Sigma-Aldrich, St. Louis, MO). Secondary antibodies were as follows: goat anti-mouse immunoglobulin G (IgG) H&L (Alexa Fluor 488), ab150113; and goat anti-rabbit IgG H&L (Alexa Fluor 555), ab150078 (Abcam, Cambridge, UK). Primary and secondary antibodies were diluted using Antibody Diluent with Background Reducing Components (Dako). Sections were mounted with Vectashield Mounting medium for fluorescence analysis with DAPI (Vector Laboratories, Burlingame, CA). Fluorescent images were taken using a BZ-9000 All-in-one Fluorescence Microscope.

### Transmission electron microscopy (TEM)

Samples were fixed with 2% glutaraldehyde (Nacalai Tesque, Kyoto, Japan) in 0.1 M sodium cacodylate buffer containing 1 mM CaCl<sub>2</sub> and 1 mM MgCl<sub>2</sub> (cacodylate buffer, pH 7.4) at 4°C for 60 minutes. The samples were rinsed with cacodylate buffer, and then postfixed with 1% OsO<sub>4</sub> (Nacalai Tesque) in cacodylate buffer at 4°C for 60 minutes. Next, they were washed with cacodylate buffer, dehydrated in a graded series of ethanol and acetone, and embedded in Quetol 651 epoxy resin (Nissin EM, Tokyo, Japan). The resin-embedded samples were trimmed and sectioned using a diamond knife

**Figure 2** Position of the familial nonsense mutation in exon 35 of the *CFAP43* gene and ciliary ultrastructure of nasal mucosa



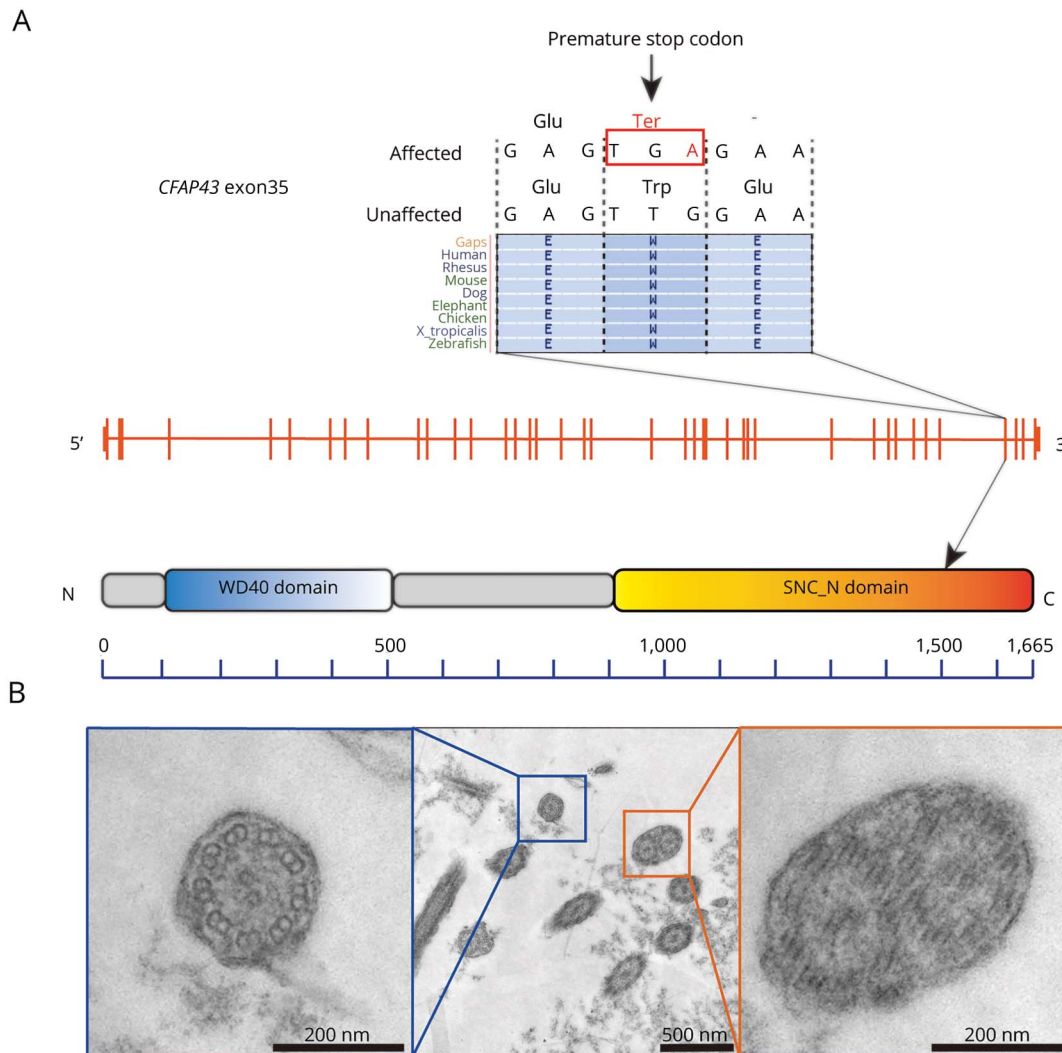

(A) The position of the familial nonsense mutation in exon 35 of the *CFAP43* gene, which is located within the SMC-N (N-terminus of structural maintenance of chromosomes proteins) domain that is highly conserved among multiple species. (B) Ciliary ultrastructure of nasal mucosa in a patient (II-1). Blue box: normal 9 + 2 axoneme. Orange box: abnormal compound cilia, involving 2 axonemes in one ciliary shaft.

on an ultramicrotome (Reichert-Jung, Vienna, Austria). Ultrathin sections were collected on grids and stained with uranyl acetate and lead citrate. The samples were examined at 80 kV under a transmission electron microscope (JEM-1230; JEOL, Tokyo, Japan).

### Data availability statement

Study data for the primary analyses presented in this report are available upon reasonable request of other investigators.

## Results

### Mutation in the family

To identify potential pathogenic changes, we performed WES on 3 members of this family (figure 1A) and identified

72 variants found only in affected individuals. To identify compelling candidates, we first filtered out simple missense variants. After filtration, 13 loci remained as candidates (supplemental data, doi.org/10.5061/dryad.d82n3f8). After Sanger sequencing of those candidates in 5 members (affected, II-1 and II-7; unaffected, II-2, II-6, and II-8), we found one variant (chr12:66838468T>C in *GRIP1*) and one nonsense mutation (chr10:105893468C>T in *CFAP43*) that segregated with the disease. A homozygous mutation in glutamate receptor-interacting protein 1 (*GRIP1*) has already been reported to be a gene causative of Fraser syndrome, a rare disorder characterized by cryptophthalmos, cutaneous syndactyly, and genitourinary anomalies.<sup>20</sup> Because none of the patients in this family showed any symptoms of Fraser syndrome, *DRIP1* was ruled out as a causative candidate. Alternatively, mutation in the gene

**Figure 3** Electropherograms, the 14-bp deletion, and quantitative RT-PCR



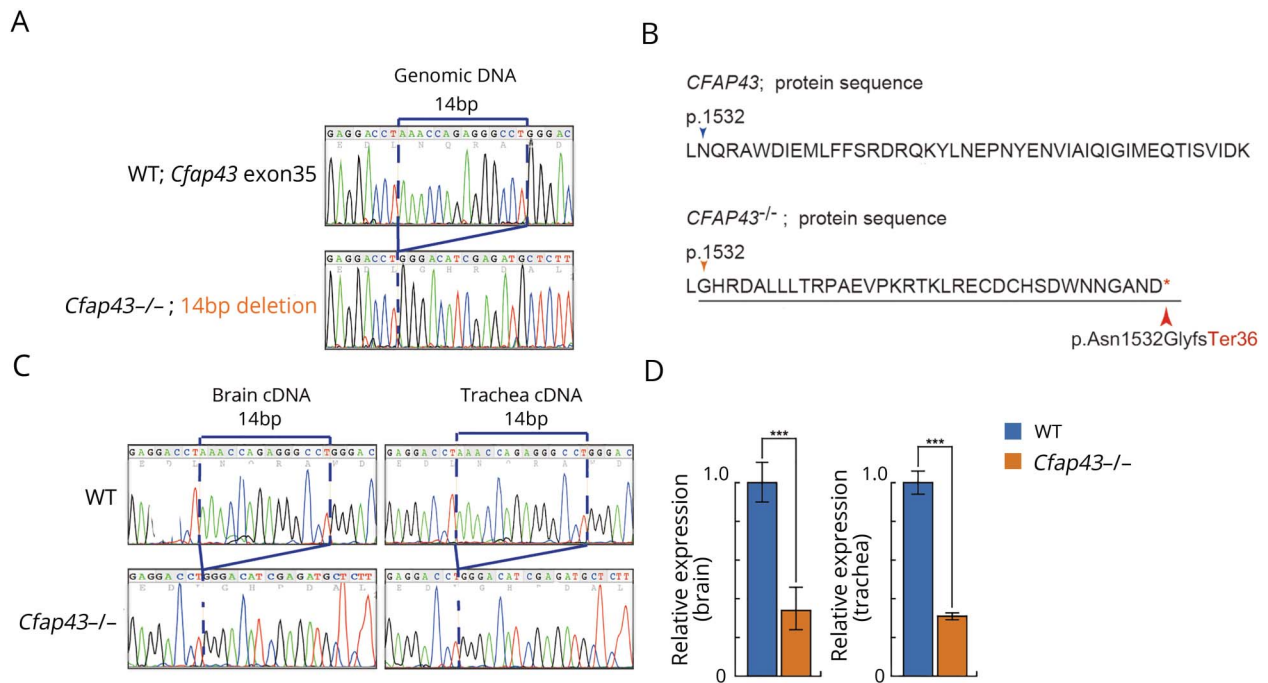

(A) Electropherograms of the 14-bp deletion in exon 35 of mouse *Cfap43* produced using CRISPR/Cas9 gene editing technology. (B) The 14-bp deletion generates a premature stop codon and is predicted to produce a truncated nonfunctional protein. (C) Electropherograms of brain and tracheal cDNA. The 14-bp deletion mutation was confirmed by RT-PCR using cDNA templates from wild-type (WT) and *Cfap43*<sup>-/-</sup> mouse tissues. (D) Quantitative RT-PCR. *Cfap43* was detected at a very low expression level in the brain and trachea of homozygous mutant mice.

encoding cilia- and flagella-associated protein 43 (*CFAP43*) has been reported to be responsible for male infertility with multiple morphologic abnormalities of flagella.<sup>21,22</sup> Because recurrent infection and hydrocephalus are frequently observed in primary cilia dyskinesia (PCD),<sup>23</sup> the ciliary dysfunction in affected individuals in this family was the most likely factor behind the pathogenesis. Since the nonsense mutation in this gene resulted in truncation of the protein, *CFAP43* is suggested to be relevant to the pathogenesis of PCD (figure 2A).

To confirm the ciliary ultrastructure in a patient, we analyzed the nasal mucosa by TEM and found a number of abnormal compound cilia (figure 2B). Considering both our genetic findings and the TEM observations, it is strongly suggested

that nonsense mutation in *CFAP43* is involved in the pathogenesis of NPH in this family.

### Phenotype of *Cfap43*<sup>-/-</sup> mice

To confirm the effect of truncation of *CFAP43* on the pathogenesis of hydrocephalus, we introduced a 14-bp deletion in exon 35 of mouse ortholog *CFAP43* using CRISPR/Cas9 gene editing technology (figure 3A). This deletion generates a premature stop codon, resulting in truncation of the *Cfap43* protein (figure 3B). The expression of frameshifted *Cfap43* mRNA in the brain and trachea of mutant mice was confirmed by RT-PCR (figure 3C). The low expression level of mutated *Cfap43* mRNA was confirmed by quantitative RT-PCR, suggesting that nonsense-mediated mRNA decay reduced the level of mRNA harboring the premature termination codon

**Table** Non-Mendelian ratios from interbreeding of *Cfap43*<sup>+/-</sup> mice

Genotype	Observed numbers (n = 51)	Expected numbers (n = 51)	$\chi^2$ value	p Value
<i>Cfap43</i> <sup>+/+</sup>	18	12.75	—	—
<i>Cfap43</i> <sup>+/-</sup>	27	25.5	0.9	0.1797
<i>Cfap43</i> <sup>-/-</sup>	6	12.75	6.0	0.0143 <sup>a</sup>
<b>Total</b>	51	51	5.8235	0.0544

<sup>a</sup> p < 0.05.



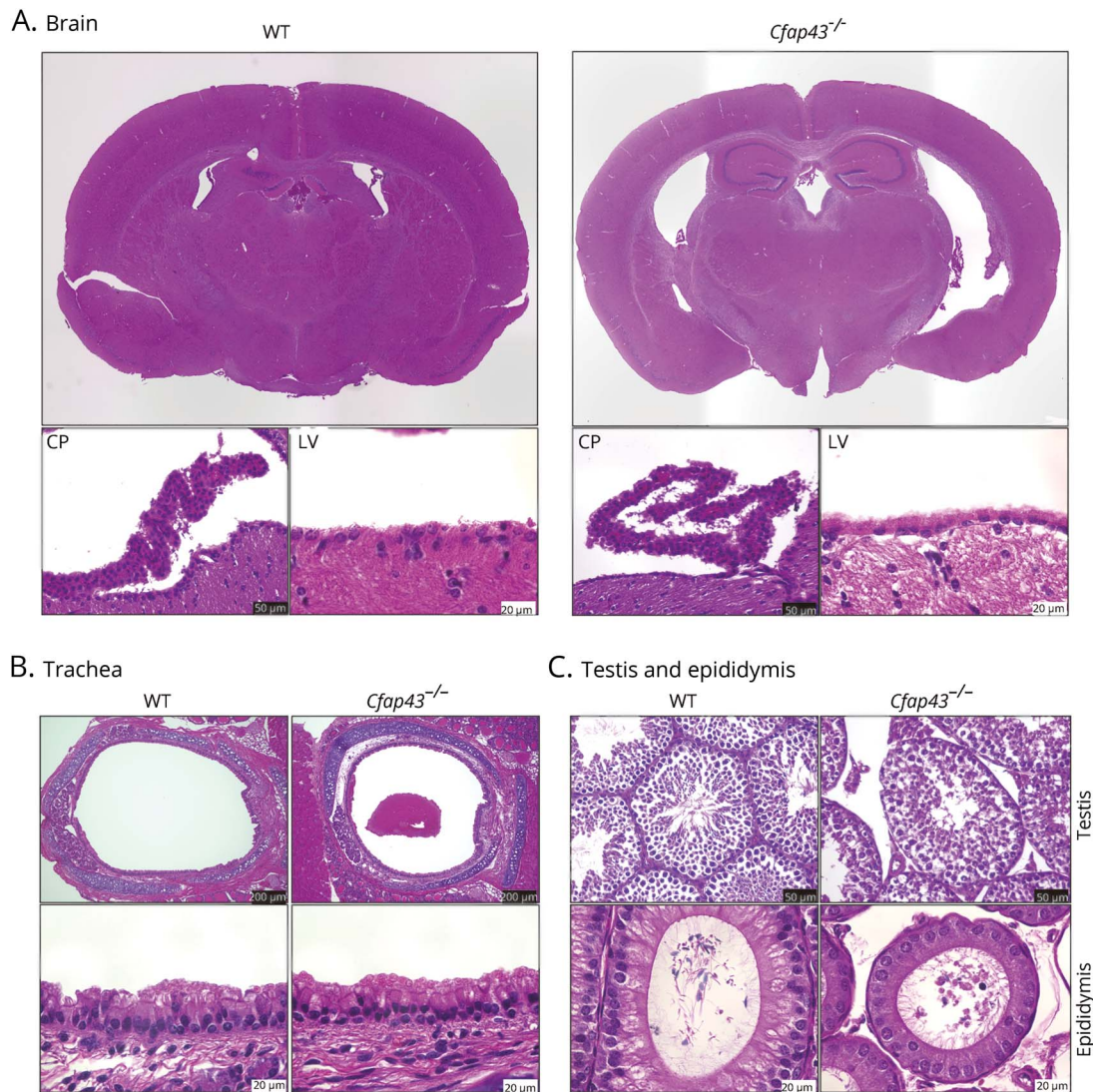

(A) *Cfap43*<sup>-/-</sup> mouse brain showed dilation of third and lateral ventricles on hematoxylin & eosin staining. Epithelial cells of the lateral ventricle and choroid plexus of *Cfap43*<sup>-/-</sup> mice did not show obvious abnormalities compared with those of wild-type (WT) mice under a conventional optical microscope. CP = choroid plexus; LV = lateral ventricle. Black scale bar = 50  $\mu$ m. White scale bar = 20  $\mu$ m. (B) Tracheal epithelial cells of *Cfap43*<sup>-/-</sup> mice did not show remarkable change on hematoxylin & eosin staining. Black scale bar = 200  $\mu$ m. White scale bar = 20  $\mu$ m. (C) In testis and epididymal tissue, distorted sperm flagella and excess cytoplasm in *Cfap43*<sup>-/-</sup> mice were found. Black scale bar = 50  $\mu$ m. White scale bar = 20  $\mu$ m.

(figure 3D). Moreover, the lower number of *Cfap43*<sup>-/-</sup> offspring from interbreeding mice indicated that embryonic lethality or development difficulties had occurred in some homozygous mutant offspring (table).

The brain of *Cfap43*<sup>-/-</sup> mice showed dilation of the third and lateral ventricles in H&E staining. Epithelial cells of the lateral ventricle, choroid plexus, and trachea of *Cfap43*<sup>-/-</sup> mice showed no obvious difference from those in WT mice on H&E staining (figure 4, A and B). In testis and epididymal tissue, distorted sperm flagella and excess cytoplasm were observed, which correspond to the findings in previous reports<sup>21,22</sup> (figure 4C). *Cfap43*<sup>+/-</sup> mice showed no obvious differences from WT mice in terms of H&E staining in testis and epididymis.

To better characterize the molecular defect of *Cfap43*<sup>-/-</sup> mice, we performed immunofluorescent staining (IF) using an antibody targeting ciliary proteins, since the loss of several proteins comprising the axoneme in sperm was previously reported in *Cfap43*-deficient mice.<sup>22</sup> In IF, decrease in number of acetylated tubulin (as a marker of cilium mortality) was found in the choroid plexus of *Cfap43*<sup>-/-</sup> mice (figure 5A). Moreover, some of the epithelial cells of the lateral ventricle and trachea of *Cfap43*<sup>-/-</sup> mice showed defect of Spef2 (as a marker of the axoneme central pair) and Rsp4a (as a marker of radial spokes) (figure 5, B and C). This IF result indicates the abnormal protein composition in the cilia of *Cfap43*-deficient mice.<sup>22</sup>

**Figure 5** Immunofluorescent staining of ciliary protein



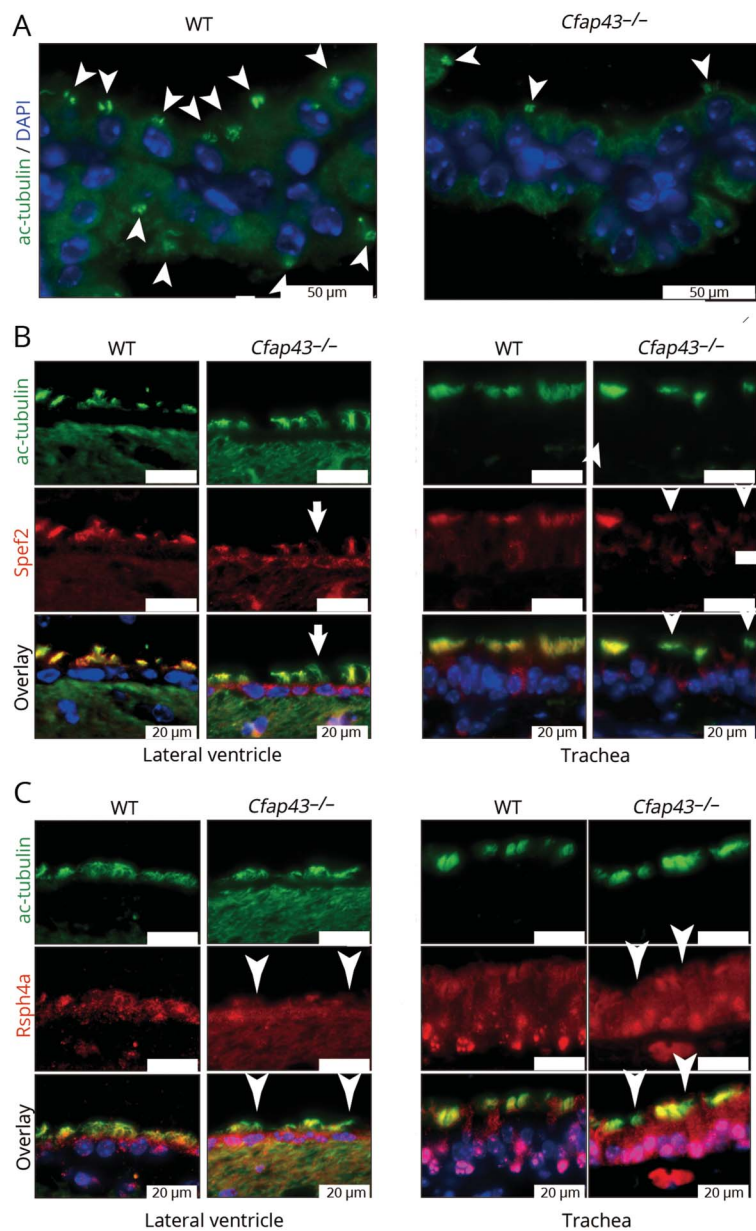

(A) Decrease in number of acetylated tubulin (white arrowheads) was found in the choroid plexus of *Cfap43*<sup>-/-</sup> mice. Green: ac-tubulin, marker of cilia. Blue: DAPI. White scale bar = 50 μm. (B) Some epithelial cells of the lateral ventricle and trachea of *Cfap43*<sup>-/-</sup> mice showed defect of Spzf2 protein. Green: ac-tubulin, marker of cilia. Red: Spzf2, a marker of the axoneme central pair. Blue: DAPI. White scale bar = 20 μm. (C) Some epithelial cells of the lateral ventricle and trachea of *Cfap43*<sup>-/-</sup> mice showed a defect of Rsp4a protein expression. Green: ac-tubulin, a marker of cilia. Red: Rsp4a, a marker of radial spokes. Blue: DAPI. White scale bar = 20 μm. (C) Some epithelial cells of the lateral ventricle and trachea of *Cfap43*<sup>-/-</sup> mice showed a defect of Rsp4a protein expression. Green: ac-tubulin, a marker of cilia. Red: Rsp4a, a marker of radial spokes. Blue: DAPI. White scale bar = 20 μm. WT = wild-type.

To better characterize the ciliary ultrastructure of *Cfap43*-deficient mice, we performed TEM analysis. TEM revealed a normal 9 + 2 axoneme in the cross-section of WT tracheal cilia (figure 6, A–C) but abnormal 8 or 10 + 2 peripheral microtubules in *Cfap43*<sup>-/-</sup> (figure 6, D–F). In addition, compound cilia were observed only in *Cfap43*<sup>-/-</sup> mice (figure 6, G–J). This result is consistent with the observation in nasal epithelia in a patient with familial NPH (figure 2B).

## Discussion

In this study, using WES, we found a nonsense mutation in *CFAP43* in a Japanese family including multiple individuals

with NPH. Subsequently, we generated *Cfap43*-deficient mice using CRISPR/Cas9, which showed the hydrocephalus phenotype with the morphologic abnormality of motile cilia mimicking human NPH. These results strongly suggest that *CFAP43* is responsible for NPH. Recent studies have reported that biallelic mutations in *CFAP43* cause male infertility with multiple morphologic abnormalities of the sperm flagella and suggested that this gene is strongly associated with the function and morphology of flagella.<sup>21,22</sup> Our results obtained from patients and model mice show that ciliary dysfunction due to *CFAP43* affects not only the testis but also other tissues including the choroid plexus and epithelial cells of the ventricles of the brain and trachea. Considering both our genetic and pathologic findings, it is highly likely that the NPH



**Figure 6** Ciliary ultrastructure of tracheal epithelium



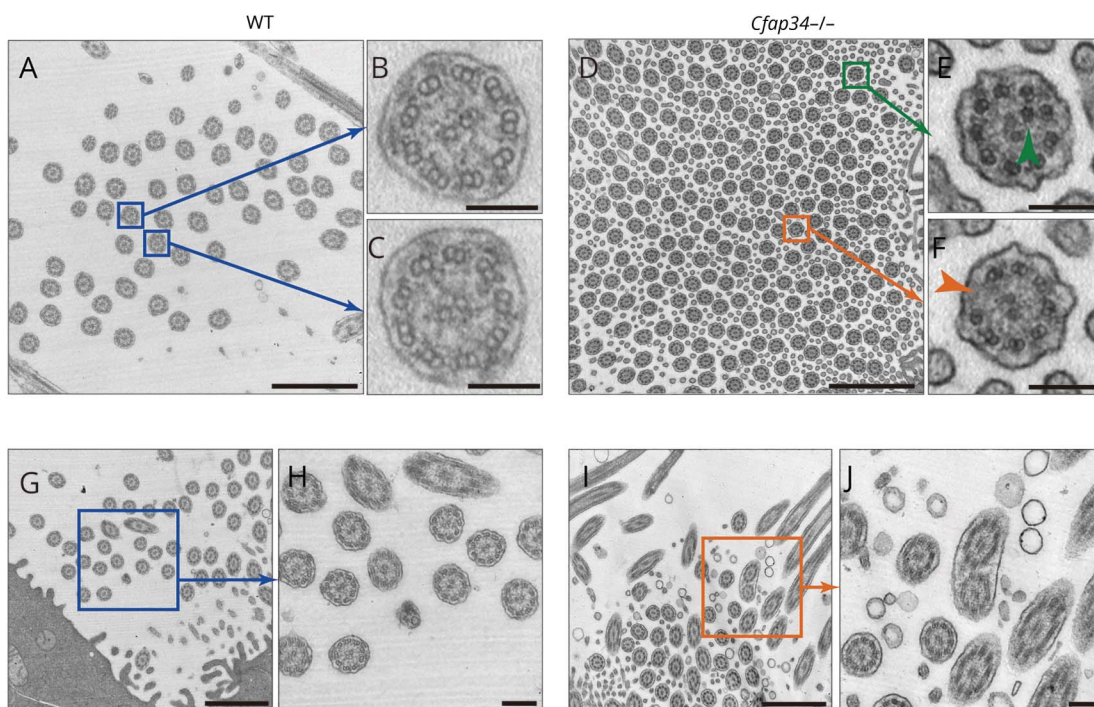

(A–C) Wild-type (WT) tracheal cilia. Blue box: The normal 9 + 2 axoneme was observed in the cross-section of WT cilia. Scale bars: a = 1  $\mu$ m; b, c = 100 nm. (D–F) *Cfap43*<sup>-/-</sup> tracheal cilia. Green box: Abnormal 10 + 2 peripheral microtubules were observed. Orange box: Abnormal 8 + 2 peripheral microtubules were observed. Scale bars: D = 1  $\mu$ m; E, F = 100 nm. (G, H) WT tracheal cilia. No compound cilia were observed. Scale bars: G = 1  $\mu$ m, H = 200 nm. (I, J) *Cfap43*<sup>-/-</sup> tracheal cilia. Compound cilia were observed. Scale bars: I = 1  $\mu$ m, J = 200 nm.

phenotype observed in this family is one of the PCD-associated symptoms caused by the haploinsufficiency of *CFAP43* in humans.

Intriguingly, the mutation identified in the family was heterozygous. PCD is usually inherited in an autosomal recessive manner,<sup>23–25</sup> and previous genetic studies of PCD showed that its symptoms were clearly observable only in cases with biallelic mutations. A recent investigation has demonstrated the N-terminal domain and C-terminal domain of *Fap43p* have different intracellular localization signals, and only the C-terminal domain of *Fap43p* localizes to the cilia.<sup>26</sup> This suggests the importance of the C-terminal domain of *CFAP43* for ciliary function in specific tissues, without redundancy to other ciliary proteins in humans. This raises the possibility that mutation in the C-terminal domain could have induced NPH even in members of the family heterozygous for this mutation. NPH could be a heterozygous phenotype and homozygous or biallelic mutations may result in an additional phenotype such as male infertility in humans. In this study, *Cfap43*<sup>-/-</sup> mice showed a considerably lower birth rate than *Cfap43*<sup>+/+</sup> and *Cfap43*<sup>+/-</sup> mice (table). The phenotypes found in humans and mice are similar to each other but are expressed at different zygotic states. This clearly suggests a species difference in the effects of the gene mutation. The molecular function and localization in the cilia of *CFAP43* are unclear; further functional studies such as confirming the

interaction and ultrastructural localization in cilia are required to reveal the pathogenicity in this NPH-affected family.

NPH often occurs in elderly people and its cause remains unclear in many patients; therefore, most patients with NPH are diagnosed with idiopathic NPH. Since it would be difficult to assume that late-onset hydrocephalus is one of the PCD-associated symptoms based only on clinical symptoms and signs, mutation screening in *CFAPs* should be useful for precise categorization leading to elucidation of the pathogenesis of NPH and the development of appropriate treatments.

### Acknowledgment

The authors thank the patients and their family members for participating in this study; Chisa Hayashida, Yukie Takahashi, Hiromu Yano, and Takahiro Motoyama for technical support in the analysis; and Edanz (edanzediting.co.jp) for editing the English text of a draft of this manuscript.

### Study funding

No targeted funding reported.

### Disclosure

Y. Morimoto, S. Yoshida, A. Kinoshita, C. Satoh, H. Mishima, N. Yamaguchi, K. Matsuda, M. Sakaguchi, T. Tanaka, Y. Komohara, A. Imamura, H. Ozawa, and M. Nakashima report

no disclosures relevant to the manuscript. N. Kurotaki has received research support from a Grant-in-Aid for Scientific Research (C) from the Japan Society for the Promotion of Science and a grant from SENSHIN Medical Research Foundation. T. Kishino reports no disclosures relevant to the manuscript. K. Yoshiura has received research support from a Grant-in-Aid for Scientific Research (B) (16H05159). S. Ono was supported by The Japan Spina Bifida & Hydrocephalus Research Foundation. Go to [Neurology.org/N](http://Neurology.org/N) for full disclosures.

## Publication history

Received by *Neurology* October 17, 2018. Accepted in final form January 22, 2019.

## Appendix Authors

Name	Location	Role	Contribution
<b>Yoshiro Morimoto, MD, PhD</b>	Nagasaki University, Japan	Author	Genetic analysis, generation of CFAP43 knockout mouse and histologic analysis, writing and drafting the manuscript
<b>Shintaro Yoshida, MD</b>	Nagasaki University, Japan	Author	Histologic analysis of mouse tissues
<b>Akira Kinoshita, PhD</b>	Nagasaki University, Japan	Author	Generation of CFAP43 knockout mouse and histologic analysis
<b>Chisei Satoh, MD, PhD</b>	Nagasaki University, Japan	Author	Transmission electron microscopy
<b>Hiroyuki Mishima, DDS, PhD</b>	Nagasaki University, Japan	Author	Genetic analysis
<b>Naohiro Yamaguchi, MD, PhD</b>	Nagasaki University, Japan	Author	Data interpretation
<b>Katsuya Matsuda, PhD</b>	Nagasaki University, Japan	Author	Histologic analysis
<b>Miako Sakaguchi, PhD</b>	Nagasaki University, Japan	Author	Transmission electron microscopy
<b>Takeshi Tanaka, MD, PhD</b>	Nagasaki University, Japan	Author	Transmission electron microscopy
<b>Yoshihiro Komohara, MD, PhD</b>	Kumamoto University, Japan	Author	Transmission electron microscopy
<b>Akira Imamura, MD, PhD</b>	Nagasaki University, Japan	Author	Data interpretation
<b>Hiroki Ozawa, MD, PhD</b>	Nagasaki University, Japan	Author	Data interpretation
<b>Masahiro Nakashima, MD, PhD</b>	Nagasaki University, Japan	Author	Data interpretation

## Appendix (continued)

Name	Location	Role	Contribution
<b>Naohiro Kurotaki, MD, PhD</b>	Kagawa University, Japan	Author	Data interpretation
<b>Tatsuya Kishino, MD, PhD</b>	Nagasaki University, Japan	Author	Generation of CFAP43 knockout mouse
<b>Koh-ichiro Yoshiura, MD, PhD</b>	Nagasaki University, Japan	Author	Genetic analysis, generation of CFAP43 knockout mouse and histologic analysis, writing, drafting, and revising the manuscript for intellectual content, study concept
<b>Shinji Ono, MD, PhD</b>	Nagasaki University, Japan	Corresponding author	Genetic analysis, generation of CFAP43 knockout mouse and histologic analysis, writing, drafting, and revising the manuscript for intellectual content, study concept

## References

- McGirr A, Cusimano MD. Familial aggregation of idiopathic normal pressure hydrocephalus: novel familial case and a family study of the NPH triad in an iNPH patient cohort. *J Neurol Sci* 2012;321:82–88.
- Huovinen J, Kastinen S, Komulainen S, et al. Familial idiopathic normal pressure hydrocephalus. *J Neurol Sci* 2016;368:11–18.
- Takahashi Y, Kawanami T, Nagasawa H, Iseki C, Hanyu H, Kato T. Familial normal pressure hydrocephalus (NPH) with an autosomal-dominant inheritance: a novel subgroup of NPH. *J Neurol Sci* 2011;308:149–151.
- Funayama M, Ohe K, Amo T, et al. CHCHD2 mutations in autosomal dominant late-onset Parkinson's disease: a genome-wide linkage and sequencing study. *Lancet Neurol* 2015;14:274–282.
- Kim HJ, Kim NC, Wang YD, et al. Mutations in prion-like domains in hnRNPA2B1 and hnRNPA1 cause multisystem proteinopathy and ALS. *Nature* 2013;495:467–473.
- Relkin N, Marmarou A, Klinge P, Bergsneider M, Black PM. Diagnosing idiopathic normal-pressure hydrocephalus. *Neurosurgery* 2005;57:S4–S16.
- McKenna A, Hanna M, Banks E, et al. The genome analysis toolkit: a MapReduce framework for analyzing next-generation DNA sequencing data. *Genome Res* 2010;20:1297–1303.
- Van der Auwera GA, Carneiro M, Hartl C, et al. From FastQ data to high-confidence variant calls: the genome analysis toolkit best practices pipeline. *Curr Protoc Bioinformatics* 2013;43:11.10.1–11.10.33.
- Wang K, Li M, Hakonarson H. ANNOVAR: functional annotation of genetic variants from next-generation sequencing data. *Nucleic Acids Res* 2010;38:e164.
- Mishima H, Sasaki K, Tanaka M, Tatebe O, Yoshiura K. Agile parallel bioinformatics workflow management using Pwrake. *BMC Res Notes* 2011;4:331–338.
- 1000 Genomes Project Consortium. A global reference for human genetic variation. *Nature* 2015;526:68–74.
- Lek M, Karczewski KJ, Minikel EV, et al. Analysis of protein-coding genetic variation in 60,706 humans. *Nature* 2016;536:285–291.
- Higasa K, Miyake N, Yoshimura J, et al. Human genetic variation database, a reference database of genetic variations in Japanese population. *J Hum Genet* 2016;61:547–553.
- Adzhubei IA, Schmidt S, Peshkin L, et al. A method and server for predicting damaging missense mutations. *Nat Methods* 2010;7:248–249.
- Kumar P, Henikoff S, Ng PC. Predicting the effects of coding non-synonymous variants on protein function using the SIFT algorithm. *Nat Protoc* 2009;4:1073–1081.
- Choi Y, Sims GE, Murphy S, Miller JR, Chan AP. Predicting the functional effect of amino acid substitutions and indels. *PLoS One* 2012;7:e46688.
- Schwarz JM, Cooper DN, Schuelke M, Seelow D. MutationTaster2: mutation prediction for the deep-sequencing age. *Nat Methods* 2014;11:361–362.
- Rozen S, Skaletsky H. Primer3 on the WWW for general users and for biologist programmers. *Methods Mol Biol* 2000;132:365–386.

19. 4Peaks software [computer program]. Version 1.8. Aalsmeer, The Netherlands: Nucleobytes; 2017. Available at: <https://nucleobytes.com/4peaks/index.html>. Accessed January 20, 2016.
20. Tessier A, Sarreau M, Pelluard F, et al. Fraser syndrome: features suggestive of prenatal diagnosis in a review of 38 cases. *Prenat Diagn* 2016;36:1270–1275.
21. Tang S, Wang X, Li W, et al. Biallelic mutations in CFAP43 and CFAP44 cause male infertility with multiple morphological abnormalities of the sperm flagella. *Am J Hum Genet* 2017;100:854–864.
22. Coutton C, Vargas AS, Amiri-Yekta A, et al. Mutations in CFAP43 and CFAP44 cause male infertility and flagellum defects in trypanosoma and human. *Nat Commun* 2018;9:686.
23. Lee L. Mechanisms of mammalian ciliary motility: insights from primary ciliary dyskinesia genetics. *Gene* 2011;473:57–66.
24. Knowles MR, Daniels LA, Davis SD, Zariwala MA, Leigh MW. Primary ciliary dyskinesia: recent advances in diagnostics, genetics, and characterization of clinical disease. *Am J Respir Crit Care Med* 2013;188:913–922.
25. Horani A, Brody SL, Ferkol TW. Picking up speed: advances in the genetics of primary ciliary dyskinesia. *Pediatr Res* 2014;75:158–164.
26. Urbanska P, Joachimiak E, Bazan R, et al. Ciliary proteins Fap43 and Fap44 interact with each other and are essential for proper cilia and flagella beating. *Cell Mol Life Sci* 2018;75:4479–4493.

# Neurology®

## Nonsense mutation in *CFAP43* causes normal-pressure hydrocephalus with ciliary abnormalities

Yoshiro Morimoto, Shintaro Yoshida, Akira Kinoshita, et al.  
*Neurology* 2019;92:e2364-e2374 Published Online before print April 19, 2019  
DOI 10.1212/WNL.00000000000007505

**This information is current as of April 19, 2019**

<b>Updated Information &amp; Services</b>	including high resolution figures, can be found at: <a href="http://n.neurology.org/content/92/20/e2364.full">http://n.neurology.org/content/92/20/e2364.full</a>
<b>References</b>	This article cites 25 articles, 1 of which you can access for free at: <a href="http://n.neurology.org/content/92/20/e2364.full#ref-list-1">http://n.neurology.org/content/92/20/e2364.full#ref-list-1</a>
<b>Citations</b>	This article has been cited by 1 HighWire-hosted articles: <a href="http://n.neurology.org/content/92/20/e2364.full##otherarticles">http://n.neurology.org/content/92/20/e2364.full##otherarticles</a>
<b>Permissions &amp; Licensing</b>	Information about reproducing this article in parts (figures, tables) or in its entirety can be found online at: <a href="http://www.neurology.org/about/about_the_journal#permissions">http://www.neurology.org/about/about_the_journal#permissions</a>
<b>Reprints</b>	Information about ordering reprints can be found online: <a href="http://n.neurology.org/subscribers/advertise">http://n.neurology.org/subscribers/advertise</a>

*Neurology*® is the official journal of the American Academy of Neurology. Published continuously since 1951, it is now a weekly with 48 issues per year. Copyright © 2019 The Author(s). Published by Wolters Kluwer Health, Inc. on behalf of the American Academy of Neurology. All rights reserved. Print ISSN: 0028-3878. Online ISSN: 1526-632X.

