Case Report

Large Benign Polyp of the Extrahepatic Bile Duct (Mimicking Bile Duct Cancer)

Takayuki Asakawa¹⁾, Masazumi Terada, Hidenobu Oshibuchi, Hiroyoshi Abiru, Takeshi Matsuo²⁾, Takashi Kanematsu³⁾

- 1) Department of Surgery, Oshibuti Hospital
- 2) Department of Pathology, Kyushu Microbiological Laboratory
- 3) Second Department of Surgery, Nagasaki University School of Medicine

An 85-year-old woman was admitted because of epigastric pain. The endoscopic examination showed the presence of duodenal ulcer. Abdominal ultrasonography and computed tomography revealed a dilatation of the common bile duct, but no apparent stones were seen in the biliary tract including the gall bladder. In addition, endoscopic retrograde cholangiography showed a filling defect, 20x30 mm in size, in the extrahepatic bile duct. The laboratory data and serum tumor makers were within normal limits. Carcinoma of the extrahepatic bile duct was tentatively made. At operation, an exploration using cholangioscopy and ultrasonography failed to reveal any malignancy. She underwent a local excision of the biliary tumor. Histological examination of the resected specimen showed a benign papillary adenoma. This case is herein reported because of rarity of the disease, which was incidentally found.

ACTA MEDICA NAGASAKIENSIA 46:77-79, 2001

Key Words: biliary tumor, papillary adenoma, local excision

Introduction

The occurrence of benign polyps in the biliary tract are comparatively rare^{1,2)}. Most of the early cancers of the bile duct reported have been polyps^{3,4)}. In addition, several reports have suggested a relationship between adenoma and cancer in the biliary tract^{5,6)}. It is therefore difficult to determine whether biliary polyps are benign or malignant at preoperative examinations.

We herein report a case of papillary adenoma aris-

Address Correspondence: Takayuki Asakawa, M.D. Department of Surgery, Oshibuti Hospital, 37-1 Satomen Mikuriya, Matsuura 859-4752, Japan TEL: +81-956-75-0311 FAX: +81-956-75-1100

ing from the extrahepatic bile duct.

Case report

An 85-year-old woman complained of epigastric pain. Physical examination revealed tenderness in the epigastric region. She had been operated on for a closure of the duodenum due to a perforated ulcer on 1993. The laboratory data, including the carcinoembryonic antigen and carbohydrate antigen 19-9 levels in the serum, were all within normal limits. The endoscopic examination revealed a duodenal ulcer. Ultrasonography showed dilatation of the extrahepatic bile duct. Computed tomography revealed dilatation and a mass region in the extrahepatic bile duct (Fig. 1). Endoscopic retrograde cholangiography disclosed a 20 x 30 mm filling defect in the common bile duct (Fig. 2).

At operation which was performed on August 21,1996, the common hepatic duct was found to be dilated. A mass was palpated in the anterior wall of the



Figure 1. Computed Tomography showed the dilatation of the extrahepatic bile duct.

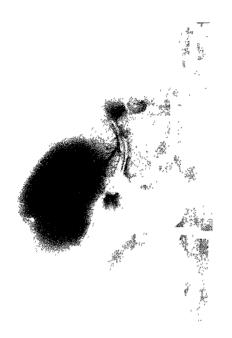

Figure 2. Endoscopic retrograde cholangiogram showed a filling defect measuring $20\ x30\ mm$ in diameter the extrahepatic bile duct.

bile duct at the junction of the cystic and common hepatic duct. There was no evidence of involvement of the perineural lymph node or direct invasion of the tumor into adjacent vascular system. No abnormality was seen in the liver or pancreas on intraoperative ultrasonography. The common hepatic bile duct was opened, and a 20 x 30 mm papillary polyp was removed by a wedge resection. Stones or other tumor in the gall-bladder or biliary tract was not seen on the intraoperative ultrasonography and choledochoscopy. The repair of the biliary duct was done by interrupted sutures. Histopathologic diagnosis of surgical specimen was papillary adenoma with no evidence of malignancy (Fig. 3a,b).

The postoperative course has been uneventful and she has been doing well 54 months after surgery.

Discussion

Benign polyp of the common bile duct are rare. Clinical findings of benign tumors in the bile duct are jaundice, pain and fever caused by luminal obstruction and cholangitis. Our patient had epigastralgia but this was probably due to duodenal ulcer.

The biliary tumor is diagnosed preoperatively by a combination of ultrasonography, computed tomography and cholangiography. Endoscopic retrograde cholangiography or percutaneous transhepatic cholangiography

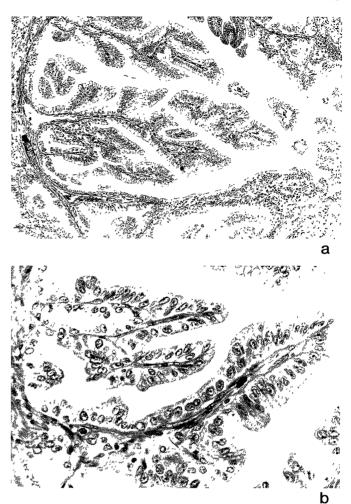

Figure 3. a, b Microscopic features of the resected bile duct tumor (Hematoxylin and Eosion).a. low magnification view of the lesion (x10). A papillary proliferation of the bile duct glands extending to the lumen without invasive growth. b. high magnification view (x100). The epithelium is composed of tall and columnar cells which accompanied the polarity of nucleus and thin stroma. No features of malignancy were observed.

are useful in diagnosing tumors of the bile duct based on the location, shape and spread of the tumor along the biliary tract. However it is difficult to determine whether a polyp is malignant or benign. Because most of the early bile duct carcinoma reported are polypoid and are similar to benign polyps in shape^{7,8)}. Moreover, several reports have suggested the existence of some relationship between adenoma and carcinoma in gall bladder⁵⁾ and extrahepatic bile duct⁶⁾. Kozuka et al⁵⁾. reported that the benign adenomas ranged in size from 3 to 12 mm in diameter, while adenomas with malignant change ranged from 12 to 35 mm in diameter. Also biliary cancer has characteristic of involvement of perineural lymph space or direct invasion of the tumor into adjacent vascular

system by ultrasonography, computed tomography. Otherwise, the preoperative and intraoperative findings were no invasion of the organ and lymph node metastasis around the biliary duct in spite of an intensive exploration. In this case, the tumor was also easy to resect because the tumor was on the anterior wall of the biliary duct and bile duct was dilated. This case has been done complete resection of the biliary tumor in pathological findings.

A local excision is a treatment of choice for solitary benign tumors of the biliary tree, with a tumor free margin to minimize the possibility of recurrence^{9,10}, and intraoperative choledochoscopy and ultrasonography should also be performed to confirm a complete clearance of the biliary duct. This case has potential of other region of extrahepatic bile duct, gall bladder and intrahepatic bile duct because case of diffuse biliary papillomatosis has been reported¹¹⁾. Postoperative observations using ultrasonography and computed tomography must also be regularly performed.

References

- Dowdy GS, Olin WG, Shelton EL, Waldron GW. Benign tumors of the extrahepatic bile ducts: Report of three cases and review of the literature. Arch Surg 85: 503-513, 1962
- Bruhans R, Myers RT. Benign neoplasms of the extrahepatic biliary ducts. Am Surg 37: 161-166, 1971
- Yamaguchi K, Enjoji M, Nakayama F. Cancer of extrahepatic bile duct: A clinicopatholgic study of immunohistochemistry for CEA, CA19-9, and p21. World J Surg 12: 11-17, 1988
- 4) Tsunoda T, Eto T, Koga M, et al. Early carcinoma of the extrahepatic bile duct. Jpn J Surg 19: 691-698, 1989
- 5) Kozuka S, Tsubone M, Yasui A, Hachisuka K. Relation of adenoma to carcinoma in gall bladder. Cancer 50: 2226-2234, 1982
- Kozuka S, Tsubone M, Hachisuka K. Evolution of carcinoma in the extrahepatic bile ducts. Cancer 54: 65-72, 1984
- Ouchi K, Matsuno S, Sato T. Long-term survival in carcinoma of the biliary tract. Analysis of prognostic factors in 146 resections. Arch Surg 124: 248-252, 1989
- Todoroki T, Okamura T, Fukao K, et al. Gross appearance of carcinoma of the main hepatic duct and its prognosis. Surg Gynecol Obstet 150: 33-40, 1980
- Marsh JL, Dahms B, Longmire WP. Cystadenoma and cystadenocarcinoma of the biliary system. Arch Surg 109: 41-43, 1974
- 10) Short WF, Nedwich A, Levy HA, Howard JM. Biliary cystadenoma; report of a case and review of the literature: Arch Surg 102: 78-80, 1971
- 11) Neumann RD, LiVolsi VA, Rosenthal Ns, Burrell M, Ball TJ. Adenocarcinoma in biliary papillomatosis. Gastroenterology 70: 778-782, 1976