Case Report

Adult T-Cell Leukemia/Lymphoma with Gastric Lesion

Takayuki Asakawa¹, Masazumi Terada¹, Shigeki Minami¹, Hidenobu Oshibuchi¹, Takeshi Matsuo²)

- 1) Department of Surgery, Oshibuchi Hospital
- 2) Department of Pathology, Kyushu Microbiological Laboratory

A case of adult T-cell leukemia/lymphoma with a gastric tumor is presented. The patient was a 72-year-old woman who had been admitted to our hospital because of epigastric pain. Upper gastrointestinal endoscopy disclosed polypoid region in the antrum of the stomach. Specimens taken from this region revealed malignant lymphoma. Although the patient was serologically positive for human T-cell leukemia virus type I antibody. A chest X-ray, abdominal ultrasonography, and whole body computed tomography revealed no lymphadenopathy. We diagnosed her to have primary gastric malignant lymphoma and thus performed a total gastrectomy with regional lymph node excision and a splenectomy. Both histological and immunohistochemical studies of the resected specimen showed the lymphoma to be a diffuse pleomorphic type with a T cell phenotype. A radical surgical resection could be performed. At nine months postoperatively, she was again admitted to our hospital because of abdominal pain. Both ultrasonography and computed tomography revealed lymph node swelling around the surrounding the para aorta. She was treated with systematic chemotherapy. Unfortunately, she died at one year after the operation.

ACTA MEDICA NAGASAKIENSIA 47:67-69,2002

Key Words: adult T-cell Leukemia/lymphoma, gastric lesion

Introduction

Primary lymphoma of the stomach is a rare disease among gastric malignancies^{1,2)}.

However, gastrointestinal involvement in patients with leukemia and lymphoma of B-cell type frequently occurs, however T-cell type remains rare³⁾⁻⁵⁾.

Gastrointestinal involvement in adult T-cell leuke-mia/lymphoma (ATL) which is caused by human T-

Adress Correspondence: Takayuki Asakawa, M.D.
Department of Surgery, Oshibuchi Hospital, 37-1 Satomen
Mikuriya-machi, Matuura 859-4752, Japan
TEL: +81-956-75-0311 FAX: +81-956-75-0100

cell lymphotropic virus type I (HTLV-I) is not rare ⁶⁾⁻⁸⁾. We herein present a case of adult T-cell leukemia/lymphoma (ATL) with malignant cell infiltration into

Case report

stomach.

A 72-years-old woman visited our hospital with epigastric discomfort in September 13, 1995. On physi cal examination, no abdominal mass, hepatosplenomegaly or systemic lymphadenopathy was observed. The laboratory data are shown in Table 1. The white blood cell count was 6000/mm³ with normal differentiation. The human T-cell lymphotrophic virus type I (HTLV-I) antibody was positive in the serum. The serum LDH and calcium levels were normal. Upper gastrointestinal endoscopy revealed a gastric polypoid lesion of the antrum (Fig1). Several specimen obtained by endscopic biopsies showed a diffuse infiltration of malignant lymphoma. Preoperatively, ultrasonography (US) and computer tomography (CT) examinations showed no evidence of either swollen lymph nodes or organ metastasis. An operation was performed on November 17,

Table 1. Laboratory data on admission

	*		
WBC	$6000 / \mu 1$	TP	7.1 g/dl
Stab	10 %	GOT	20 IU/I
Seg	52 %	GPT	21 IU/I
Ео	2 %	LDH	298 IU/l
Mono	4 %	Alp	191 IU/I
Ly	31 %	LAP	45 IU/I
RBC	$401 \times 10^4 / \mu 1$	BUN	15.2 mg/dl
Hb	10.9 g/dl	Cr	0.7 mg/dl
Hct	35 %	Na	141 mEq/l
Plt	$26.5 \times 10^4 / \mu \text{ I}$	K	4.3 mEq/l
		Cl	106 mEq/l
		Ca	9.0 mg/dl
		CEA	2.5 ng/ml
		HTLV-I	positive

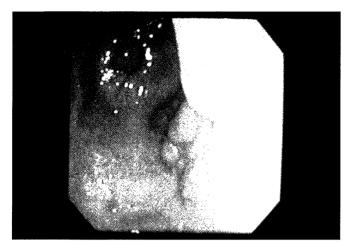

Figure 1. Endosopic findings of the stomach reveals a polypoid lesion on an antrum.

1995.

At operation, the liver, omentum, small and large bowels were normal. A total gastrectomy with a regional lymph node excision and splenectomy were performed.

A histological examination of the resected specimen showed that the lymphoma cell diffusely infiltrated into the submucosal layer of the stomach on polypoid lesion (Fig2a).

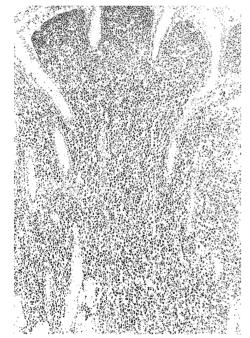

Figure 2a. Histological examination of the resected specimen showed diffuse infiltration of abnormal lymphocytes into the submucosal layer.

Also the infiltration into specimens from other areas was noted.

The tumor was composed of medium to large sized

lymphoma cells (Fig2b).

Immunohistochemical examinations of the specimens were positive for UCHL-1 and negative for L-26. In addition, tumor showed no involvement of the regional lymph nodes.

During follow-up, a swollen lymph node surrounding the para-aorta was detected by abdominal US and CT at 9 months after the initial operation. The patient was treated with systematic combination chemotherapy (750 mg/mm² of cyclophosphamide, 50 mg/mm² of doxorubicin hydrochloride, 1.4 mg/mm² of vincristine sulfate, and 100 mg/mm² of prednisolone acetate). Though two cycles of the chemotherapy was done, the size of the lymph node showed no change. Laboratory examinations revealed an elevated LDH and calcium level. Thereafter, the patient developed multiple organ failure and died 1 year after the operation.

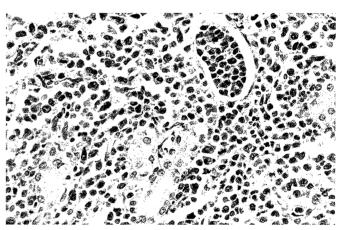

Figure 2b. The tumor was composed of pleomorphic, small to large sized lymphocytes with nuclear irregularity.

Discussion

Adult T-cell lymphoma is a new disease entity, reported by Uchiyama et al in 1977⁹⁾. The clinical symptoms of ATL are highly characteristic¹⁰⁾. For example, hepatosplenomegaly, systemic lymphadenopathy, rashes, and bone marrow involvement are usually observed and the gastrointestinal tract is frequently involved. Sakata et al⁸⁾ describes endoscopic features of gastric involvement of ATL were classified into three types the types of ATL: diffuse type (including multiple ulcers and diffuse erosions), tumor forming type (including submucosal tumor-like lesion, multiple polypoid lesions, and tumors with ulceration), and giant fold type. Also 30.3% of patients with ATL had gastric involvement.

In another study, Dawson et al.¹²⁾ indicated five major symptoms as the criteria for primary malignant

lymphoma of the intestinal tract: no palpable superficial lymphadenopathy, no enlarged mediastinal lymph nodes evident on chest radiographs, normal total and differential WBC counts, predominant bowel lesions at laparotomy, and no tumor in the liver or spleen.

Our patient had a polypoid lesion in the stomach. However, no other organ infiltration was found either at admission or during the operation. Consequently the present case met all these criteria. This case is considered to be a case of primary gastric lymphoma with ATL. In addition, the staging was stage I based on the Ann-Arbor system¹³⁾. Otherwise pathological findings show the diffuse infiltration of lymphoma cell into submocosal layer on the polypoid lesions and the other lesions. Namely this case was not primary gastric lymphoma and was gastric involvement of ATL.

Several reports have showed a combination of surgery, post operative irradiation or/and chemotherapy to be effective for treating the gastric ATL with regional node involvement^{10,14),15)}. Gastric involvement of ATL was one of the prognostic factors in acute type ATL, whereas it had no influence on the prognosis of lymphoma type ATL⁸⁾.

In case of gastric lymphoma positive for human T-cell leukemia virus type I, smear of periperal blood and endoscopic examination was important for the diagnosis of leukemia type or lymphoma type. It is difficult to judge the indication of operation for gastric lymphoma with ATL. Combination chemotherapy would be the best treatment for Gastric lymphoma with ATL.

References

- 1) Connors J, Wise L. Management of gastric lymphomas. $Am\ J\ Surg\ 127:102-108,\ 1974$
- Contreary K, Nance FC, Becker WF. Primary lymphoma of gastrointestinal tract. Ann Surg 191: 593-598, 1980
- Seo IS, Binkley WB, Warner TFC, Warfel KA. A combined mor phologic and immunologic approach to the diagnosis of gstrointestinal lymphomas. I. Malignant lymphoma of the stomach (a clinicopathologic study of 22 cases). *Cancer* 49: 493-501, 1982
- Dragosies B, Bauer P, Radaszkiewiez T. Primary gastrointestinal non-Hodgkins Lymphomas: a retrospective clinicopathologic study of 150 cases. *Cancer* 55: 1960-1973, 1985
- 5) Kanavaros P, Lavergne A, Galian A, Houdart R, Bernard JF. Primary gastric peripheral T-cell malignant lymphoma with helper/inducer phenotype: first case report with a complete histological ultrastructural and immunochemical study. *Cancer* 61: 1602-1610, 1988
- 6) Shimoyama M, Minato K, Saito H, et al. Comparison of adult T-cell leukemia-lymphoma and cutaneous T-cell lymphoma. *Jpn J Clin Oncol* 9: 357-372, 1979
- Jaffe ES, Blattner WA, Blayney DW, et al. The pathologic spectrum of adult T-cell leukemia/lymphoma in the United States. Am J Surg Pathol 8: 263-275, 1984
- 8) Sakata H, Fujimoto K, Iwakiri R, et al. Gastric lesions in 76 patients with adult T-cell leukemia/lymphoma. *Cancer* 78: 396-402
- Uchiyama T, Yodoi J, Sagawa K, Takatsuki K, Uchino H. Adult Tcell leukemia: Clinical and hematologic features of 16 cases. *Blood* 50: 481-491. 1977
- 10) Kubonishi I, Daibata M, Yano S, et al. Gastric lymphoma associated with human T-cell leukemia VIrus Type I. Arch Intern Med 147: 603-605, 1987
- 11) Shimoyama M. Diagnostic criteria and classification of clinical subtypes of adult T- cell leukemia-lymphoma: a report from the Lymphoma Study Group. Br J Haematol 79: 428-437,1991
- 12) Dawson IM, Cornes JS, Morson BC. Primary malignant lymphoid tumors of the intestinal tract: report of 37 cases with a study of factors influencing prognosis. Br J Surg 49: 80-89, 1961
- 13) Carbone PP, Kaplan HS, Musshoff K, Smithers DW, Tubiana M. Report of the committee on Hodgkin staging classification. Cancer Res 31: 1860-1861, 1971
- 14) Katabami S, Hinoda Y, Ohe Y, et al. Adult T-cell leukemia/lymphoma (lymphoma type) with remarkable gastric lesions: A case report. *Gastroenterologia Japonica* 27: 95-101, 1992
- Kojima H, Ikeda H, Kubo T, et al. HTLV-I associated gastric lymphoma. Zentralbl Pathol 138: 351-354, 1992