scientific reports



OPEN Effect of inverted internal limiting membrane flap technique on small-medium size macular holes

Kanako Yamada, Akio Oishi[⊠], Mao Kusano, Hirofumi Kinoshita, Eiko Tsuiki & Takashi Kitaoka

Inverted internal limiting membrane (ILM) flap technique was developed to achieve macular hole (MH) closure in large MH and refractory cases. In this study, we evaluate the effect of the technique for small-medium size MH. We recruited patients who underwent vitrectomy for small-medium size (< 400 µm) MH with either inverted ILM flap technique (flap group) or with conventional ILM peeling (peeling group). Using propensity score, 21 eyes of 21 patients in the peeling group were matched against 21 eyes of 21 patients in the flap group. We compared MH closure rate, postoperative visual acuity, and recovery of the external limiting membrane (ELM) and ellipsoid zone (EZ). The MH closure rate was not different between the two groups (flap vs peeling: 90% vs 100%, P = 0.49). Whereas there was no significant difference in visual acuity improvement between the two groups, the flap group showed more disruption of the ELM 3 months after surgery and of the EZ at 3 and 6 months after surgery (P = 0.02, P = 0.03, and P = 0.04, respectively). The result suggested that inverted ILM flap technique does not have additional benefits for small-medium size MHs and may delay recovery of retinal integrity.

A macular hole is characterized by a full thickness central foveal hole and causes metamorphopsia and vision loss. Since Kelly et al.¹ reported pars-plana vitrectomy (PPV) for treating macular holes (MHs) in 1991, it has become a standard treatment for MHs²⁻⁶. While the MH closure rate was improved with internal limiting membrane (ILM) peeling⁷, it was still suboptimal in large MHs⁸. In 2010, Michalewska et al.⁹ reported the inverted ILM flap technique for large idiopathic MHs. The technique consists of partial peeling of the ILM and placing the flap over the MH. The authors reported that the technique increased the rate of complete MH closure to 98% for large idiopathic MHs (>400 μ m) compared with 88% with conventional PPV and ILM peeling.

Although the inverted ILM flap technique was originally developed for large MHs, myopic MHs, and MH retinal detachment¹⁰⁻¹³, the technique is sometimes used for small-medium size MHs^{14,15}. The risks and benefits of this approach have yet to be determined.

In this study, the MH closure rate, postoperative best-corrected visual acuity (BCVA), and recovery of the external limiting membrane (ELM) and ellipsoid zone (EZ), which are closely associated with postoperative BCVA¹⁶⁻²⁰, were compared in the inverted ILM flap technique and conventional ILM peeling in small-medium size MHs.

Material and methods

This was a retrospective, nonrandomized, comparative study. The study was approved by the Nagasaki University Hospital Clinical Research Ethics Committee and complied with the Declaration of Helsinki. Information about this study was made public, and patients were given the opportunity to refuse to participate in this study. The ethics committee waived the need for written informed consent.

Patients who underwent vitrectomy for MH at Nagasaki University Hospital between July 2014 and October 2017 were recruited. Among the participants, patients whose minimum MH diameter was < 400 µm, full-thickness MH were included. Exclusion criteria were recurrent and secondary MHs, high myopia (axial length \geq 27 mm), and MH with retinal detachment.

Standard 3-port 25-gauge pars plana vitrectomy was performed with Constellation Vision System (Alcon Surgical, Ft. Worth, TX, USA). Triamcinolone acetonide was used to visualize the vitreous. Selection of inverted ILM

Department of Ophthalmology and Visual Sciences, Graduate School of Biomedical Sciences, Nagasaki University, Sakamoto 1-7-1, Nagasaki 852-8102, Japan. ^{\Zem}email: akio.oishi@nagasaki-u.ac.jp

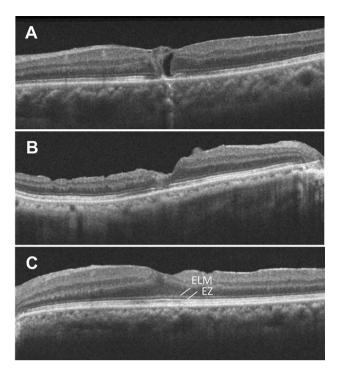

Figure 1. Recovery of the external limiting membrane (ELM) and ellipsoid zone (EZ) were assessed with a score using spectral-domain optical coherence tomography (SD-OCT). Score 0: defect, 1: indistinct, 2: continuous. (A) ELM: 0, EZ: 0 (B) ELM: 1, EZ:1 (C) ELM: 2, EZ: 2

flap technique or conventional ILM peeling was according to the surgeons' discretion. The ILM peeling (peeling group) consisted of peeling and complete removal of the ILM in a circular fashion around the MH. The inverted ILM flap (flap group) consisted of making the ILM flap and covering the MH with the flap or filling the flap into the MH. If necessary, an ophthalmic viscoelastic device was placed on the inverted ILM flap to prevent shifting. Sulfur hexafluoride (SF₆) gas was used for tamponade in all cases. Cataract surgery was performed simultaneously when needed. After the operation, patients were directed to maintain the face-down position for about 1 week.

The BCVA measurements and spectral domain OCT imaging (CirrusHD-OCT 5000, Carl Zeiss Meditec, Oberkochen, Germany) of horizontal and 5 raster scans covering a 6 mm × 6 mm area were performed in all patients at baseline and 1, 3, 6, and 12 months after the surgery. The BCVA was measured with a Landolt C chart and converted to logarithm of minimum angle of resolution (logMAR) equivalents for statistical analysis. At baseline, the minimum and the base diameters of the MH were measured manually using a built-in caliper. The minimum MH diameter was measured at the narrowest part of the MH, and the base diameter was measured at the base of the MH just above the pigment epithelium. After the surgery, recovery of the ELM and EZ were assessed within the central 2 mm area with a score of 0: defect, 1: indistinct, or 2: continuous (Fig. 1). Assessments were made by two doctors and discussed in case of mismatch.

Statistical analysis. SPSS version 26 (IBM Japan, Tokyo, Japan) was used for statistical analysis.

To adjust for the selection bias for the procedure, we employed propensity score matching. Propensity score matching is a method that can be used to evaluate the effect of a treatment by accounting for the covariates that affect probability of receiving the treatment. The score is estimated with logistic regression analysis using variables presumed to be associated with both treatment and outcome. We can match each participant who underwent intervention to one or more participant who do not underwent the intervention. In the present study, we selected age, minimum MH diameter, MH base diameter, axial length, stages of MH, duration of symptoms, and preoperative BCVA as covariates.

One patient in the ILM peeling group was matched to one patient in the inverted ILM group based on the propensity score. Data are presented as frequencies for categorical variables and as means±standard deviation or medians and interquartile range (IQR) (25th to 75th percentiles) for continuous variables.

The differences between two groups were assessed using Fisher's exact test for categorical variables and Wilcoxon's rank-sum test for continuous variables. The change in BCVA in each group was assessed using the Steel test. The primary outcome measure was postoperative BCVA, and the secondary outcome measures were MH closure and the recovery of ELM and EZ on OCT at the 12-month follow-up examination.

A value of P < 0.05 was considered significant.

Results

Sixty-nine eyes of 68 patients were identified. After propensity score matching, 21 eyes of 21 patients in the peeling group were matched against 21 eyes of 21 patients in the flap group.

	Pre matching						
	Flap n=21		Peeling n=48		1		
	(SD)	(IQR)	(SD)	(IQR)	Р		
Age, median, years	66.2 (10.6)	68.0 (59.5-74.0)	66.1 (7.6)	66.0 (62.0-70.8)	0.88		
Pre-op BCVA, logMAR	0.70 (0.3)	0.70 (0.46-1.00)	0.66 (0.3)	0.70 (0.43-0.82)	0.35		
Snellen	20/100	20/100	20/91	20/100			
Minimum MH diameter, μm	278.6 (80.7)	288.0 (224.0-348.5)	252.3 (90.2)	269.0 (168.0-326.0)	0.27		
Base diameter, µm	686.0 (195.7)	704.0 (511.5-811.0)	667.0 (257.6)	644.5 (505.3-763.0)	0.39		
Axial length, mm	23.8 (1.2)	23.7 (22.6-25.02)	23.4 (1.3)	23.4 (22.5–24.2)	0.20		
Stage 3 or 4 (%)	19 (90.5)	19 (90.5)	32 (66.7)	32 (66.7)	0.04		
Duration of symptoms, m	2.5 (3.7)	2.0 (1-2.0)	2.1 (1.3)	2.0 (1.0-2.0)	0.44		
	Post matching						
	Flap n=21		Peeling n = 21				
	(SD)	(IQR)	(SD)	(IQR)	Р	Standardized difference	
Age, median, y	66.2 (10.6)	68.0 (59.5-74.0)	66.6 (7.0)	67.0 (64.5–69.5)	0.94	0.045	
Pre-op BCVA, logMAR	0.71 (0.3)	0.70 (0.46-1.0)	0.73 (0.3)	0.70 (0.52-0.91)	0.94	0.098	
Snellen	20/102	20/100	20/107	20/100		0.098	
Minimum MH diameter, μm	278.6 (80.7)	288.0 (224.0-348.5)	276.0 (84.5)	288.0 (224.5-339.0)	0.89	0.031	
Base diameter, µm	686.0 (195.7)	704.0 (511.5-811.0)	708.1 (276.6)	629.0 (570.0-764.5)	0.70	0.092	
Axial length, mm	23.8 (1.2)	23.7 (22.6–25.0)	23.6 (1.4)	23.6 (22.7–24.5)	0.51	0.178	
Stage 3 or 4 (%)	19 (90.5)	19 (90.5)	19 (90.5)	19 (90.5)	0.70	0	
Duration of symptoms, m	2.4 (3.6)	2.0 (1.0-2.0)	2.3 (1.5)	2.0 (1.0-2.8)	0.25	0.061	

Table 1. Preoperative baseline characteristics before and after propensity score matching of the flap group and the peeling group. Wilcoxon's rank-sum test, Fisher's exact test. *BCVA* best-corrected visual acuity, *MH* macular hole, *logMAR* logarithm of minimum angle of resolution, *pre-op* pre-operative, *SD* standard deviation, *IQR* interquartile range (25th to 75th percentiles).

	Flap		Peeling		
	n=21		n=21		Р
MH closure rate (%)	19 (90.5)		21 (100)		0.49
Post-op BCVA	logMAR (SD)	Snellen	logMAR (SD)	Snellen	
1 M	0.49 (0.33)	20/62	0.43 (0.21)	20/54	0.81
3 M	0.42 (0.30)	20/53	0.32 (0.17)	20/42	0.29
6 M	0.36 (0.26)	20/46	0.27 (0.18)	20/37	0.27
12 M	0.28 (0.24)	20/38	0.24 (0.24)	20/35	0.48

Table 2. Postoperative changes in BCVA and the MH closure rate of the flap group and the peeling group. Wilcoxon's rank-sum test, Fisher's exact test. *BCVA* best-corrected visual acuity, *MH* macular hole, *logMAR* logarithm of minimum angle of resolution, *SD* standard deviation, *post-op* postoperative.

.....

The baseline characteristics before and after propensity score matching of the flap group and the peeling group are shown in Table 1. There were no significant differences in age, preoperative BCVA, minimum MH diameter, base diameter, axial length, or duration of symptoms between the two groups before and after propensity score matching. The percentage of stage 3/4 MH eyes was higher in the flap group before propensity score matching, but this difference was not present after the matching, indicating that the two groups were successfully matched. Three eyes were already pseudo phakic in each group. Seventeen eyes in the flap group and 18 eyes in the peeling group underwent cataract surgery.

The MH was closed in all cases (21/21) in the peeling group. Meanwhile, anatomical closure was not achieved in 2 eyes (9.5%) in the flap group. In both cases, the inverted flap could not be confirmed on OCT taken 1 week after the surgery. We assumed that the flap was torn off or dislocated and failed to cover the MH. In one case, superior flap was employed in the first surgery and the remaining lower ILM was used to cover the MH. In the other case, there was no remaining ILM around the foveola. Thus, free ILM patch was taken from parafovea and was filled it into the MH. MH closure was achieved in both cases. There was no significant difference in the MH closure rate between the groups (P = 0.49).

The visual outcome is shown in Table 2 and Fig. 2.

In the flap group, a significant improvement was noted at 3 months after the surgery and thereafter. Meanwhile, the peeling group showed significant improvement of vision as early as one month after surgery.

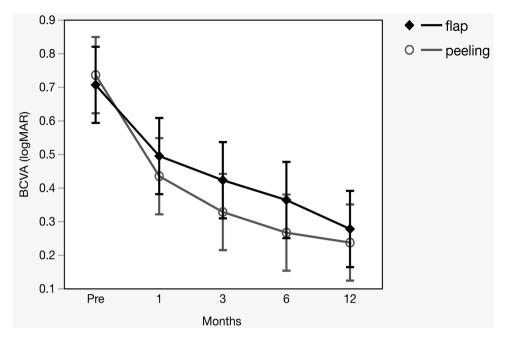

Figure 2. Change of pre-operative and postoperative best-corrected visual acuity (BCVA) in the flap group versus the peeling group. The change in BCVA in each group was assessed using the Steel test. Dot plots represent mean values, and whiskers represent 95% confidence intervals.

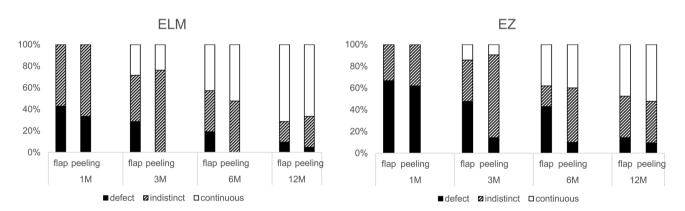

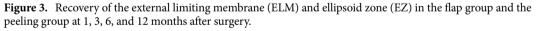

Nonetheless, there was no significant difference between the two groups in the postoperative BCVA at each time point (P = 0.81, P = 0.29, P = 0.27, and P = 0.48, respectively).

Recoveries of the ELM and EZ were evaluated using OCT images. Though both groups showed gradual recovery, the peeling group showed better anatomical status at 3 and 6 months after surgery (Fig. 3). The score for the ELM was higher in the peeling group at 3 months after surgery (P=0.02), and the score for the EZ was higher in the peeling group at 3 and 6 months after surgery (P=0.03, P=0.04, respectively).

To investigate the reason for the delayed ELM and EZ recovery in the flap group, a subgroup analysis was performed by the invert method (cover: 5 eyes or fill: 16 eyes). There was no significant difference between the cover group and the fill group in the MH closure rate (80.0% vs 93.8%, P = 0.43). Meanwhile, improvement of BCVA was better in the cover group than in the fill group at 3 and 6 months after surgery (-0.53 vs -0.21, P = 0.047 and -0.60 vs -0.26, P = 0.047, respectively); this difference was not observed at 12 months after surgery (P = 0.17) (Table 3). The morphological changes of the ELM and EZ in the subgroups are shown in Fig. 4. The cover group had significantly higher scores for ELM and EZ recovery than the fill group at 3 months after the surgery (P = 0.01 and 0.004, respectively).

Discussion

In the present study, conventional ILM peeling and inverted ILM flap technique were compared in eyes with small-medium size MHs (<400 μ m) using propensity score matching. The results showed that ILM flap technique, particularly ILM filling into the MH, delays functional and morphological recovery, though no difference was observed at 12 months after the surgery.

	Cover		Fill		
	n = 5		n=16		Р
MH closure rate (%)	4 (80.0)		15 (93.8)		0.43
BCVA change	logMAR (SD)	Letters	logMAR (SD)	Letters	
1 M-pre	- 0.40 (0.3)	20	- 0.15 (0.3)	8	0.07
3 M-pre	- 0.53 (0.3)	27	- 0.21 (0.3)	11	0.047
6 M-pre	- 0.60 (0.3)	30	- 0.26 (0.3)	13	0.047
12 M-pre	- 0.65 (0.3)	33	- 0.36 (0.3)	18	0.17

Table 3. Postoperative changes in BCVA and the MH closure rate of the cover group and the fill group. Wilcoxon's rank-sum test, Fisher's exact test. *BCVA* best-corrected visual acuity, *MH* macular hole, *logMAR* logarithm of minimum angle of resolution, *pre* pre-operative, *SD* standard deviation.

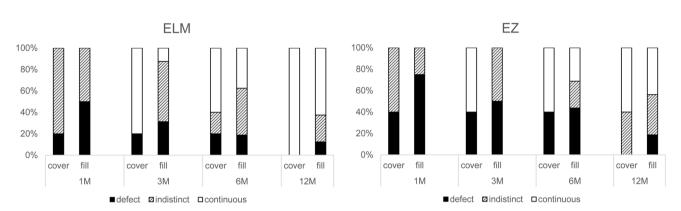

Figure 4. Recovery of the external limiting membrane (ELM) and ellipsoid zone EZ) in the cover group and the fill group at 1, 3, 6, and 12 months after surgery.

In the present study, propensity score matching was used to adjust baseline factors between the peeling and flap groups. Whereas both groups showed similar characteristics even before propensity score matching, there was a slight difference in the percentage of stage 3/4 cases. Propensity score matching successfully adjusted the difference.

The MH closure rate was not different between the flap and peeling groups, probably because the closure rate is already high in conventional peeling. Visual outcome was not different between the two groups as well. However, improvement in BCVA was slower in the flap group; visual improvement at one month after surgery was significant in the peeling group, but not in the flap group. Evaluation of OCT images also showed a tendency for slower recovery of outer retinal integrity in the flap group. There were significant differences in ELM and EZ recovery at three and six months after the surgery.

Many variations of the inverted ILM flap technique have been reported to date^{21–23} since Michalewska et al.⁹ reported it using temporal ILM flap. Several reports dealing with large MHs also showed that the recovery of the outer retinal layer is delayed with inverted ILM flap compared to conventional ILM peeling^{24, 25}. These results indicate that the inverted ILM flap technique is associated with delayed functional and morphological recovery. Further, some reports^{26–29} found that the cover technique outperformed the fill-in technique in functional outcomes. The present study included patients who underwent surgery between 2014 and 2017. At that time, these variations were not well established, and the present study includes many cases who underwent fill-in technique. That may partly explain the slow recovery in ILM flap group.

There can be some explanations for the delayed recovery after ILM flap technique, particularly fill-in technique. Shiode et al.³⁰ reported that the ILM functions as a scaffold for the proliferation and migration of Müller cells, and it may promote Müller cell activation. Migrating Müller cells secrete neurotrophic factors that may promote glial hypertrophy. It is suggested that this glial hypertrophy contributes to MH closure. The inverted ILM flap technique, particularly when the ILM flap is filled into the MH, may promote glial hypertrophy in the space that should be filled with neural retina and may inhibit extension of the ELM and EZ. Delayed morphological recovery after ILM filling was also suggested in a previous study³¹. Although the technique is certainly useful for refractory cases such as large MH and MH retinal detachment, the promoted glial hypertrophy may be superfluous for small/medium size.

This study has some strengths and limitations. Propensity score matching was used, and the outcomes were compared in baseline-matched cohorts. Thus, the observed differences can be attributed to the difference in surgical procedures. The selection of the surgical technique was at the surgeon's discretion and many cases underwent fill-in technique, which is a limitation of this comparative study. Other limitations include the retrospective design and the small sample size. The results need to be confirmed in other cohorts.

In conclusion, there was no significant difference between the flap group and the peeling group in the postoperative BCVA at each time point. The ILM flap technique, particularly ILM fill technique, for small-medium size MHs has no significant beneficial effect on the MH closure rate and may delay the recovery of the outer retinal layer compared to the conventional ILM peeling technique. Surgeons should note that the ILM flap technique is not a panacea for all MHs. The appropriate technique should be applied for each case

Received: 30 July 2021; Accepted: 24 December 2021 Published online: 14 January 2022

References

- Kelly, N. E. & Wendel, R. T. Vitreous surgery for idiopathic macular holes: Results of a pilot study. Arch. Ophthalmol. 109, 654–659 (1991).
- Freeman, W. R. *et al.* Vitrectomy for the treatment of full-thickness stage 3 or 4 macular holes. Results of a multicentered randomized clinical trial. The Vitrectomy for Treatment of Macular Hole Study Group. *Arch. Ophthalmol.* 115, 11–21 (1997).
- 3. Korobelnik, J. F. *et al.* Autologous platelet concentrate as an adjunct in macular hole healing: A pilot study. *Ophthalmology* **103**, 590–594 (1996).
- Leonard, R. E. 2nd., Smiddy, W. E., Flynn, H. W. Jr. & Feuer, W. Long-term visual outcomes in patients with successful macular hole surgery. *Ophthalmology* 104, 1648–1652 (1997).
- Thompson, J. T., Smiddy, W. E., Glaser, B. M., Sjaarda, R. N. & Flynn, H. W. Jr. Intraocular tamponade duration and success of macular hole surgery. *Retina* 16, 373–382 (1996).
- Wendel, R. T. et al. Vitreous surgery for macular holes. Ophthalmology 100, 1671–1676 (1993).
- Park, D. W., Sipperley, J. O., Sneed, S. R., Dugel, P. U. & Jacobsen, J. Macular hole surgery with internal-limiting membrane peeling and intravitreous air. Ophthalmology 106, 1392–1397 (1999) (Discussion 1397–1398).
- 8. Christensen, U. C. *et al.* Value of internal limiting membrane peeling in surgery for idiopathic macular hole stage 2 and 3: A randomised clinical trial. *Br. J. Ophthalmol.* **93**, 1005–1015 (2009).
- Michalewska, Z., Michalewski, J., Adelman, R. A. & Nawrocki, J. Inverted internal limiting membrane flap technique for large macular holes. *Ophthalmology* 117, 2018–2025 (2010).
- Hayashi, H. & Kuriyama, S. Foveal microstructure in macular holes surgically closed by inverted internal limiting membrane flap technique. *Retina* 34, 2444–2450 (2014).
- Kinoshita, T., Onoda, Y. & Maeno, T. Long-term surgical outcomes of the inverted internal limiting membrane flap technique in highly myopic macular hole retinal detachment. Graefes Arch. Clin. Exp. Ophthalmol. 255, 1101–1106 (2017).
- Kuriyama, S. et al. Efficacy of inverted internal limiting membrane flap technique for the treatment of macular hole in high myopia. Am. J. Ophthalmol. 156, 125-131.e121 (2013).
- Wu, T. T., Kung, Y. H., Chang, C. Y. & Chang, S. P. Surgical outcomes in eyes with extremely high myopia for macular hole without retinal detachment. *Retina* 38, 2051–2055 (2018).
- Jeancolas, A. L., Foveau, P., Leroy, B., Berrod, J. P. & Conart, J. B. Anatomical and functional results of macular hole surgery using a temporal inverted internal limiting membrane flap. Experience with 24 cases. J. Fr. Ophtalmol. 41, 939–944 (2018).
- Takai, Y., Tanito, M., Sugihara, K., Kodama, T. & Ohira, A. Temporal inverted internal limiting membrane flap technique for a macular hole patient unable to maintain postoperative prone positioning. *Retin. Cases Brief Rep.* 10, 323–326 (2016).
- Baumann, C. et al. Effect of inverted internal limiting membrane flap on closure rate, postoperative visual acuity, and restoration of outer retinal layers in primary idiopathic macular hole surgery. *Retina* 40, 1955–1963 (2020).
- Inoue, M. et al. Spectral-domain optical coherence tomography images of inner/outer segment junctions and macular hole surgery outcomes. Graefes Arch. Clin. Exp. Ophthalmol. 247, 325–330 (2009).
- Sano, M., Shimoda, Y., Hashimoto, H. & Kishi, S. Restored photoreceptor outer segment and visual recovery after macular hole closure. Am. J. Ophthalmol. 147, 313-318.e311 (2009).
- Shimozono, M., Oishi, A., Hata, M. & Kurimoto, Y. Restoration of the photoreceptor outer segment and visual outcomes after macular hole closure: Spectral-domain optical coherence tomography analysis. *Graefes Arch. Clin. Exp. Ophthalmol.* 249, 1469–1476 (2011).
- Wang, M., Yu, Y., Wang, Z., Liang, X. & Liu, W. Surgical treatment for traumatic macular holes: Reconstructive changes in foveal microstructures and visual predictors analysis. *Ophthalmologica* https://doi.org/10.1159/000510149 (2020).
- Chou, H. D. et al. Nasal or temporal internal limiting membrane flap assisted by sub-perfluorocarbon viscoelastic injection for macular hole repair. Am. J. Ophthalmol. 223, 296–305 (2021).
- Chou, H. D. et al. Single-layer inverted internal limiting membrane flap versus conventional peel for small- or medium-sized full-thickness macular holes. Am. J. Ophthalmol. https://doi.org/10.1016/j.ajo.2021.08.016 (2021).
- Shin, M. K., Park, K. H., Park, S. W., Byon, I. S. & Lee, J. E. Perfluoro-n-octane-assisted single-layered inverted internal limiting membrane flap technique for macular hole surgery. *Retina* 34, 1905–1910 (2014).
- Iwasaki, M., Kinoshita, T., Miyamoto, H. & Imaizumi, H. Influence of inverted internal limiting membrane flap technique on the outer retinal layer structures after a large macular hole surgery. *Retina* 39, 1470–1477 (2019).
- 25. Kase, S. *et al.* Clinical and histological evaluation of large macular hole surgery using the inverted internal limiting membrane flap technique. *Clin. Ophthalmol.* **11**, 9–14 (2017).
- Cacciamani, A. et al. Inverted ILM-flap techniques variants for macular hole surgery: Randomized clinical trial to compare retinal sensitivity and fixation stability. Sci. Rep. 10, 15832 (2020).
- 27. Faria, M. Y. *et al.* Inverted internal limiting membrane flap techniques and outer retinal layer structures. *Retina* **40**, 1299–1305 (2020).
- Iwasaki, M., Miyamoto, H. & Imaizumi, H. Effects of inverted internal limiting membrane technique and insertion technique on outer retinal restoration associated with glial proliferation in large macular holes. *Graefes Arch. Clin. Exp. Ophthalmol.* 258, 1841–1849 (2020).
- Park, J. H., Lee, S. M., Park, S. W., Lee, J. E. & Byon, I. S. Comparative analysis of large macular hole surgery using an internal limiting membrane insertion versus inverted flap technique. Br. J. Ophthalmol. 103, 245–250 (2019).
- 30. Shiode, Y. *et al.* The role of inverted internal limiting membrane flap in macular hole closure. *Invest. Ophthalmol. Vis. Sci.* 58, 4847–4855 (2017).
- Rossi, T. et al. Macular hole closure patterns associated with different internal limiting membrane flap techniques. Graefes Arch. Clin. Exp. Ophthalmol. 255, 1073–1078 (2017).

Author contributions

H.K., E.T., K.T. obtained the data. K.Y., A.O., and M.K. analyzed the data. K.Y. and A.O. wrote the main manuscript and figures. All authors reviewed the manuscript and contributed to critical revision.

Competing interests

T. Kitaoka received grants and lecture fees from Alcon Japan (Tokyo, Japan), NIDEK (Gamagori, Japan), HOYA (Tokyo, Japan), and AMO Japan (Tokyo, Japan). A. Oishi received grants and lecture fees from Alcon Japan. None of the other authors have any conflicts of interest.

Additional information

Correspondence and requests for materials should be addressed to A.O.

Reprints and permissions information is available at www.nature.com/reprints.

Publisher's note Springer Nature remains neutral with regard to jurisdictional claims in published maps and institutional affiliations.

Open Access This article is licensed under a Creative Commons Attribution 4.0 International License, which permits use, sharing, adaptation, distribution and reproduction in any medium or format, as long as you give appropriate credit to the original author(s) and the source, provide a link to the Creative Commons licence, and indicate if changes were made. The images or other third party material in this article are included in the article's Creative Commons licence, unless indicated otherwise in a credit line to the material. If material is not included in the article's Creative Commons licence and your intended use is not permitted by statutory regulation or exceeds the permitted use, you will need to obtain permission directly from the copyright holder. To view a copy of this licence, visit http://creativecommons.org/licenses/by/4.0/.

© The Author(s) 2022